# Glomerular Bacillary Entrapment - A Rare Case Scenario

Dr.G.S.ThiriveniBalajji<sup>1</sup> || Dr.T.Jeyasingh<sup>2</sup> ||Dr.C.Lalitha<sup>3</sup> ||Dr.A.Arjunan<sup>4</sup>

<sup>1</sup>Associate Professor, Pathology Department, Coimbatore Medical College, India.

Abstract: As per World Health Organization data, approximately 36.9 million people were infected with HIV/AIDS in the year 2014. Coexistent Tuberculosis in HIV positive patient is increasing in incidence. We discuss a case of diffuse global granulomatous glomerulonephritis in an HIV positive patient. The glomeruli are studded with numerous acid fast bacilli. We highlight the patient because of the rarity of such bacillary load in tissue sections and its ominous prognostic implication.

**Keywords**: acid –fast bacilli, glomerulonephritis, Mycobacterium tuberculosis, genitourinary tuberculosis

#### I. Introduction

According to WHO, there were approximately 36.9 million people worldwide living with HIV/AIDS by the end of 2014. Also it is estimated that approximately 34 million people have died from AIDS related causes. The Human Immunodeficiency virus is epidemic in causing increases in the number of tuberculosis cases, particularly in Africa, with increases expected in South East Asia [1]. We are presenting a case report in an HIV infected patient with septicemic spread of Tubercle bacilli. The rarity is because of the bacillary entrapment in the glomeruli highlighted with Ziehl-Neelson stain.

# II. Case Report

- **2.1Case History**: A 28 year old man with seropositivity for HIV- I infection presented with chronic productive cough, fever, dysuria and pedal edema. His renal parameters including blood urea and serum creatinine were elevated being 70mg/dl and 3.1 mg/dl respectively. Urine report revealed broad waxy hyaline casts and numerous bacilli. Complete haemogram revealed Haemoglobin to be 6 gm/dl and total WBC count being 3600 cells/cu.mm.Chest X-ray revealed no significant findings. Tuberculin test had no yielding points. In sputum examination and culture no significant finding was present. Ultrasonography of the abdomen and pelvis revealed multiple echogenic areas in the kidney. Ultrasound guided biopsy of kidney was performed and submitted for histopathological analysis.
- **2.2Microscopy**: Histopathology of kidney revealed multiple epithelioid cell granulomas with extensive caseous necrosis both in the glomeruli and in the tubulo interstitial area. Inflammatory cells predominantly histiocytes, lymphocytes infiltrated into the glomerular tuft and the Bowman's space and extended to the periglomerularinterstitium. Periarteritis and fibrinoid necrosis were focally present in the arterioles and small arteries running through the renal parenchyma.
- **2.3 Special stain**: Ziehl Neelson stain was performed and it revealed numerous acid fast bacilli trapped in the glomeruli of the kidney.
- **2.4 Diagnosis**: On the basis of histopathological findings and special stain reports a diagnosis of Diffuse Global Granulomatous Glomerulonephritis was arrived. The patient was treated as per the guidelines for Genitourinary Tuberculosis.
- **2.5 Differential Diagnosis:** Granulomatous diseases of the kidney include the following:
- 1. Sarcoidosis
- 2. Xanthogranulomatous pyelonephritis
- 3.Malakoplakia
- 4. Fungal Infection
- 5. Parasitic infection
- 6. Urate Nephropathy
- 7. Vasculitis
- 8. Drug hypersensitivity

DOI: 10.9790/0853-15192126 www.iosrjournals.org 21 | Page

<sup>&</sup>lt;sup>2</sup>Associate Professor&Head, Forensic Medicine Department, Coimbatore Medical College, India.

<sup>&</sup>lt;sup>3</sup>Professor of Pathology & Head, Pathology Department, Coimbatore Medical College, India.

<sup>&</sup>lt;sup>4</sup>Professor of Pathology, Pathology Department, Coimbatore Medical College, India.

Our patient had granuloma and caseous necrosis in the routine staining and Ziehl-Neelson stain revealed numerous acid- fast bacilli which favors a diagnosis of Diffuse Global Granulomatous Tuberculosis.

Considering the patient as having Genito Urinary Tuberculosis the patient was treated with Anti-Tuberculous drugs as per the standard regimen.

### III. Discussion

- **3.1Epidemiology**: Tuberculosis is one of the leading cause of deaths worldwide accounting for 8 to 10 million new cases and 1.9 to 3 million deaths each year  $^{[2]}$ . Among these Genito Urinary Tuberculosis is the most common extrapulmonary site of infection, and it occurs in 5 % of patients  $^{[3,4]}$ .
- **3.2 Age Group**: Genito Urinary Tuberculosis usually affects young to middle aged patients, 75 % of them being younger than 50 years old. Our patient is 28 years old.
- **3.3 Clinical Features**: Patients of Genito Urinary Tuberculosis usually present with symptoms when bladder is involved. Thus, storage symptoms, dysuria and hematuria are the most common clinical features. 5.7% of patients develop end stage renal chronic renal failure <sup>[2]</sup>. Our patient had abnormal renal function tests and was in end stage chronic renal failure as indicated by broad waxy hyaline casts in the urine.
- 3.4 Diagnostic Modalities: Imaging studies of Kidney including
- 1. Intravenous Urography
- 2. Bilateral percutaneous Nephrostomogram
- 3. Retrograde pyelography
- 4. Ultra sonogram
- 5. CT Scan

Wang et al noted three patterns in renal involvement in IVU. It includes a. multiple stricture sites b. Single stricture site c. Auto nephrectomy <sup>[5]</sup>.Other abnormalities including cavitary lesions and calyceal deformity can also occur. Imaging techniques are usually 90% sensitive for Genito Urinary Tuberculosis.

However, most of the patients do not have radiographic or clinical evidence of pulmonary involvement during the diagnosis of Genito Urinary Tuberculosis.

Polymerase Chain Reaction for Mycobacterium tuberculosis in the urine is one of the most applicable test as it yields result within 24 to 48 hours. In our patient, ultrasonographic finding was multiple echogenic areas in the kidney.

- **3.5 Gross**: In the kidney, the lesions usually measure up to 3 mm in diameter and usually are pale or white. Spread to the renal pelvis produces a tuberculous pyelonephritis that may even progress to a pyonephrosis like lesion, also known as a "cement" or "putty" kidney<sup>[6]</sup>.
- **3.6Sites Involved In Kidney**: Tuberculosis may involve the kidney as part of generalized disseminated infection or as localized genitourinary disease. When renal involvement occurs as a part of disseminated infection as in miliary tuberculosis, tubercles are found scattered throughout the renal substance, mostly in the cortex. Medullary involvement is usually due to reactivation. Loop of Henle is the preferred site for localization of granuloma. This further leads to papillary necrosis with further spread to collecting system and lower urinary tract.

When the lower urinary tract is involved, it results in fibrosis and contraction of the collecting system, ureter and bladder. In our patient diffuse and global involvement of the glomeruli were noted.

When there is haematogenous dissemination, initially bilateral renal parenchyma is affected. Microscopically it begins as a small, cortical microabscess composed of neutrophils, later on evolving into granuloma and leading to caseous necrosis. Our patient had granuloma with caseous necrosis and demonstrable acid fast bacilli in the glomeruli.

**3.7Probable Reason For AFB In Glomeruli**: When the patient is immunosuppressed, the granulomas may be less well formed and organisms may be more readily demonstrated. Caseous necrosis is seen less frequently when the immunosuppression is severe<sup>[7]</sup>. The lesions may be more diffuse and poorly formed than the usual miliary lesions; the granulomatous response consists of histiocytic cells with abundant pale cytoplasm, packed with organisms.

In our patient as he was immunocompromised rampant invasion of the bacilli to the kidney was seen. This illustration depicts the Tubercle bacilli spreading haematogenously, trying to get filtered by

DOI: 10.9790/0853-15192126 www.iosrjournals.org 22 | Page

the glomeruli, thus concentrated heavily in the glomeruli and causing diffuse global granulomatous glomerulonephritis.

The endothelial cells of the glomerulus have fenestrae that are negatively charged and are 70 to 90 nanometers in diameter [8]. The size of Mycobacterium tuberculosis ranges from 1000 to 4000 nanometer in length and 200 to 500 nanometer in width. Hence, thebacilli were retained in the glomerulus limited by the glomerular basement membrane.

**3.8 Course of The Disease:**Latent foci of extrapulmonarytuberculous foci are reactivated after a decrease in immunity occurring due to malnutrition, diabetes mellitus, steroid administration, Use of immunosuppressant drugs and immunodeficiency states. The usual latent period between acquiring pulmonary infection and clinical genitourinary tuberculosis is approximately 22 years <sup>[2]</sup>.

# 3.9 Complications of Genito Urinary Tuberculosis: Complications include

- 1. Perinephritis
- 2. Perinephric abscess
- 3. Fistulae
- 4. Psoas abscess
- 5. Renal failure
- 6. Amyloidosis
- 7. Squamous metaplasia

### 3.10 Review OfLiterature:

S.No	Author	Year	No. of patients	Gender	Age	Summary
1.	William.I.	1974	102 patients	72	Mean age of	Evidence of prior incidence of
	Christensen			male	the men was	tuberculosis, could be helpful in
	MAJ,MC			patients	29 (18 – 59	the diagnosis of genitourinary
				and 30	years)	disease which might occur 20 or
				female	Women was	more years after initial
				patients	31 ( 17 – 66	pulmonary infection [9].
				•	years)	1
2.	Harvey Simon et	1977	78 patients	-	-	Patients with genitourinary
	al					tuberculosis had features of
						local organ dysfunction rather
						than systemic symptoms of
						infection [10].
3.	Matthew R.Wein	1985	45 foci of	-	-	Extrapulmonary tuberculosis
	M.D., et al		extrapulmonary			remains an important infectious
			infection was			disease problem despite the
			diagnosed in			overall decrease in incidence of
			38 patients.			tuberculosis[11].
4.	Andre A	2008	8961 patients	-	Mean age	Extrapulmonary sites occur in
	Figueiredo MD		•		40.7 years	10 % of tuberculosis patients.
	Ph D and				( range 5 to	Urogenital tuberculosis, occurs
	Antonia.M.Lucon,				88 years)	in 30 – 40 % of all
	MD, Ph d				,	extrapulmonary patients next to
	,					lymph node involvement <sup>[2]</sup> .
						Tymph hode in voivement.

# **IV. Conclusion**

Genito Urinary Tuberculosis is a term coined by Windbolz in the year 1937<sup>[12]</sup>. Tuberculosis is the commonest worldwide cause of mortality from infectious diseases<sup>[13]</sup> with nine million cases and two million fatalities per year<sup>[14]</sup>. Worldwide 15 % of Tuberculous patients are co-infected with HIV and in HIV –endemic areas<sup>[15]</sup>.Renal tuberculosis is relatively uncommon, but the risk of acquiring the disease is increased in immunosuppressed individuals. The morphology of the lesions depends on the site of infection, the virulence of the organism, and the immune status of the patient<sup>[16]</sup>.

Mycobacterium involving the kidney should also be considered in HIV patients with disseminated tuberculosis so that appropriate therapy is instituted to improve the quality of life. Systematic search to detect Genito Urinary Tuberculosis in the early stages, must be given due importance. Groups at risk for developing Genito Urinary Tuberculosis must be defined.

DOI: 10.9790/0853-15192126 www.iosrjournals.org 23 | Page

# Images:

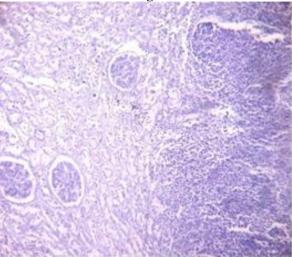

Fig 1: H & E staining of renal biopsy (x 4X)

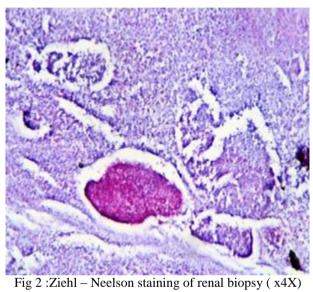

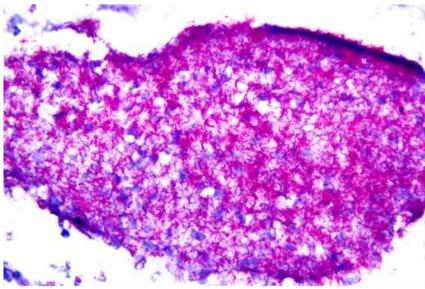

Fig 3: Low power view of acid fast bacilli in the glomeruli (x 10 X)

DOI: 10.9790/0853-15192126 24 | Page www.iosrjournals.org

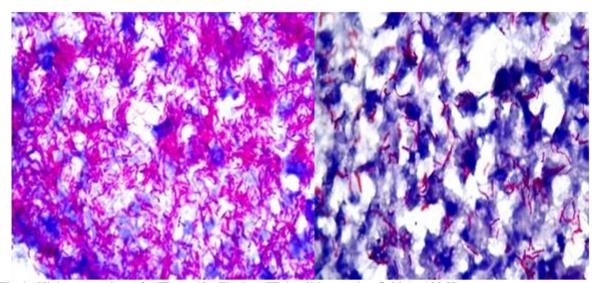

Fig 4 : High power view of AFB (x 40x)Fig 5 : AFB in oil immersion field (x 100 X)

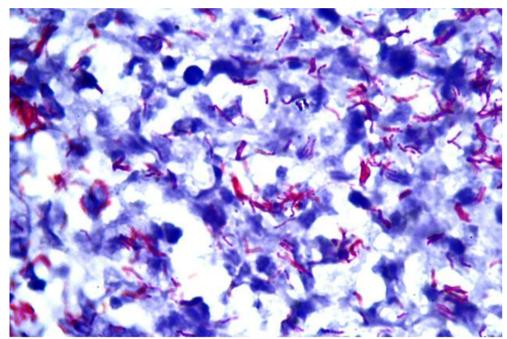

Fig 6: Acid – fast bacilli in Oil- immersion field in renal parenchyma (x 100X)

#### References

- [1]. Mario C.Raviglione, MD; Dixie E Snider Jr,MD,MPH; ArateKochi,MD,MPH Global epidemiology of Tuberculosis Morbidity and Mortality of a Worldwide Epidemic. JAMA.1995;273(3):220 226.
- [2]. Andre A Figueiredo, MD, PhD and Antonia.M.Lucon, MD, PhD Urogenital Tuberculosis: Update and Review of 8961 cases from the World Literature. Reviews in Urology.2008 Summer; 10(3):207 217.
- [3]. el-Badawi AA. Bilharzialpolypi of the Urinary Bladder. Br J Urol 1966; 38:24 35.
- [4]. Ibrahim A. The relationship between Urinary bilharziasis and Urolithiasis in Sudan. Br J Urol 1978:50: 294-7
- [5]. Wang L J , Wu C F, Wong YC, Chuang CK, Chu SH, Chen CJ. Imaging findings of urinary tuberculosis on excretory urography and computerized tomography. J Urol. 2003; 169: 524 8
- [6]. Ross MJ, Klotman PE. Recent progress in HIV-associated nephropathy. J Am SocNephrol 2002;13:2997
- [7]. Eastwood JB, Dilly SA, Grange JM: Tuberculosis, leprosy and other mycobacterial diseases. In: Infections of the Kidney and Urinary tract, edited by Cattell WR, Oxford, Oxford University Press,1996, pp 291-318
- [8]. Norreland H; Christemen,KL (1994). –Early narrowed afferent arteriole is a contributor to the development of hypertension "- Hypertension (Danish Biomembrane Research Centre) 24:301 308. Retrieved July 2011.
- [9]. Christensen, William I MAJ, MC- Genitourinary tuberculosis: Review of 102 cases; Medicine September 1974 Vol.53- Issue 5 :ppg 377 390.
- [10]. Harvey B.Simon MD, Allan J, Weinstein M.D, Lawrence J. Kunz Ph.d Genitourinary tuberculosis. Clinical features in a general hospital population The Americal Journal of Medicine. September 1977, Vol63(3):410 -420.
- [11]. Matthew R.Wein M.D., George F.Thornton M.D., Extrapulmonary tuberculosis. Experience of a community hospital and review of the literature. The American Journal of Medicine October 1985, Vol.79(4): 467 -478.

- Gupta NP. Genito urinary tuberculosis. Indian J Urol. 2008; 24: 355
- [12]. [13]. Muttarak M, Chieng Mai WN, Lojarapiwat B. Tuberculosis of the genitourinary tract: Imaging features with pathological
- correlation. Singapore Med j. 2005; 46:568 74.

  World Health Organization Global tuberculosis control: key findings from the December 2009 WHO report. Weekly Epidemiological Record 2010 Vol. 85 No.9 pp.69 -79 [14].
- Suleman Merchant, AlpaBharati and Neesha Merchant Tuberculosis of the genitourinary system Urinary tract tuberculosis: [15]. renal tuberculosis - part I. The Indian Journal of radiology and Imaging 2013 Jan - Mar; 23 (1): 46 - 63
- [16]. Eastwood JB, Corbishley CM, Grange JM. Tuberculosis and the kidney. J Am SocNephrol. 2001; 12:1307 -14.

DOI: 10.9790/0853-15192126 www.iosrjournals.org 26 | Page