Study of intra operative frozen sections in an Oncopathology depa rtment

Dr. J.Sahayaraj¹, Dr. V.Ramya²

¹(Department of Pathology, Kilpauk Medical college, India) ²(Department of Pathology, Kilpauk Medical college, India) Corresponding author- Dr.V.Ramya

Abstract: Intraoperative consultation with the Pathologist is required in oncological surgeries in deciding about the margin status, nodal deposits and sometimes to establish the primary diagnosis. This is done with the use of Cryostat, commonly known as Frozen section where tissue is frozen in a refrigerated chamber and sections a recut and stained and reports can be communicated to the surgeon within 20 minutes of receiving the specimen. In our study we have analysed retrospectively such material received during a period of one year in the Oncopa thology Department and the results are compared to permanent sections prepared using conventional methods to look for any discrepancy. The study also included the type of tissue received for frozen section and the variou s types of reports requested during a surgical procedure.

Key words: Frozen section, sentinel nodes, margins, metastatic deposits

Date of Submission: 12-03-2018

Date of acceptance: 04-04-2018

-

I. INTRODUCTION

Frozen sections or Cryosections are very useful in a surgical oncology department because intraoperati ve tissue diagnosis can be given within 20 minutes of receiving the tissue sample.^[1] The technique involves cutt ing thin sections of the received sample in a microtome kept inside a freezing chamber (CRYOSTAT) which is maintained at -20 to -30° C and staining the sections in Haematoxylin and Eosin stain and studying the slide pref erably in a side room near the Operation Theater. Frozen section is regarded as the most definitive form of intra operative consultation as it involves the microscopic examination of tissue designated by the surgeon as important.^[1]

The common indications for frozen sections^[2] are as follows

-to make an intraoperative decision regarding further surgery during the procedure, like in a malignant ovarian t umour.^[1]

-Assess margins to rule out tumor infiltration

-to assess the adequacy of diagnostic tissue like in a bone biopsy

-Lymph nodal status including sentinel node assessment.

In many of the oncological surgeries when there is possibility of nodal metastasis, the surgical procedur e may be modified accordingly. Hence frozen section is frequently used to assess the nodal status in many cases including oropharyngeal carcinoma, upper GI carcinomas, Carcinoma Penis, Ovarian tumors etc.

Another common practice is to examine the margin status to assess the presence or absence of tumor in filtration in the margin to decide on the adequacy of resection.

A sentinal node biopsy is the most frequently asked report in a frozen section during breast surgeries. A sentinal node is the first lymph node in a drainage basin to receive lymphatic fluid and metastatic deposits are first anticipated in this site.^[3] It is identified by injection of radioactive colloid and blue dye in to the primary bre ast biopsy site. The affected nodes are then removed for study. It helps to decide about the extent of surgery in p atients with positive nodes.

In Gynaecological surgeries the commonly received specimens are ovaries and uterine specimens and margins from vulvectomy specimens^[4]. In ovaries and uterus the frozen section diagnosis may direct the surgeon to perform or defer lymph node dissection and other staging procedures.

In surgeries of malignancies of oropharyngeal region, mucosal lesions are sent for frozen section diagn osis for immediate evaluation of the specimen, to ensure adequacy of resection or proceeding with an immediate wider resection or to help in deciding on neck dissection. It is also helpful in deciding if additional tissue must b e excised if the margin is involved.

The most common specimen sent for frozen section is lymph nodes for identification of nodal metastasi s as it may help to initiate the performance of a nodal dissection and its extention.

II. Materials And Methods

This is a retrospective study of all frozen sections done in the Oncopathology Department of the cancer center in Govt Royapettah hospital attached to Govt. Kilpauk Medical College, Chennai. The study was carried out with all the frozen sections done during a period of one year with the total number of 99 cases in the Oncop athology Department.

The principal aim of the study was to analyse and categorise the type of specimen sent for frozen sectio ns and their indications in connection with the operative procedure. The secondary aim was to compare the froze n section reports with Permanent histopathological sections using the conventional technique and analyse the se nsitivity and specificity of the frozen section biopsy.

Our specimens included various organs and tissues like sentinel node biopsies in Breast carcinomas, St atus of margins in oral malignancies to decide the extent of the excision, Ovarian cysts to rule out any malignant component, Peritoneal deposits to decide on staging and treatment plan, in some bone tumors to inform the surg eon about the representative biopsy tissue and tissue bits from breast lumps to rule out malignancy and decide o n the type of surgery.

Frozen tissues were cut in to thin sections and stained with Haematoxylin and Eosin staining procedure and reports conveyed to the operating team.

These reports were compared with permanent histopathology reports using conventional procedure and the accuracy of frozen section diagnosis was analysed.

studied the distribution of the cases (Fig 1) is tabled here (Table 1):					
S.No.	Tissue/Organ	Total No.			
1	Lymph Nodes	47			
2	Ovary	17			
3	Margins from various malignant growths	10			
4	Suspected metastatic nodules from various organs/sites	8			
5	Breast	7			
6	Lesions from Oropharynx	3			
7	Soft tissue swelling	2			
8	Bone tumors	2			
9	Pancreas	1			
10	Thyroid	1			
11	Lung	1			

III. Observation And Results

In the 99 cases studied the distribution of the cases(Fig 1) is tabled here(**Table 1**):

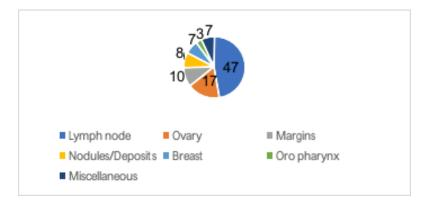

Fig1 : Distribution of cases

Lymph Node

We received a total of 47 lymph nodes for frozen section study which included sentinel nodes, lymph nodes found in the drainage area of various organs with malignant growths like oropharynx, ovary, esophagus a nd stomach including perigastric nodes, peripancreatic nodes and pelvic nodes.

Out of these 47 cases, 36 cases were reported as having Reactive hyperplasia only(Fig 3). 8 cases were found to have metastatic deposits (Fig 2) and one case was reported as Lymphoproliferative disorder which was later reported in the permanent sections as Non Hodgkins lymphoma. One case was reported as Caseating granulomatou s lymphadenitis.

There was one false-positive report of metastatic deposit which was found to be reactive node in the permanent sections. Another was a false-negative one which was reported as reactive hyperplasia but permanent sections r evealed adenocarcinomatous deposit. The false -negative report may be due to failure to freeze the entire node o r to cut more than one level for histologic evaluation.^[5]

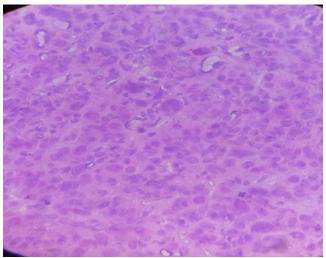

Fig 2 Squamous cell carcinoma deposits in cervical node in a case of oral malignancy

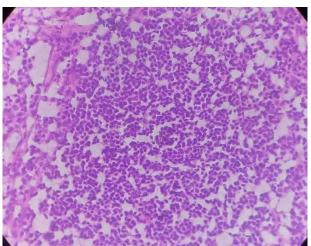

Fig 3 Reactive follicular hyperplasia in a node

Ovary

We received 17 cases of ovarian lesions which included cystic swellings and cystic and solid ovarian tu mors.14 of these cases were found to be Benign lesions ranging from Serous cystadenoma and Mucinous cystad enoma. One case was reported as Malignant, a case of Papillary Serous Cystadenocarcinoma. One case was reported as inconclusive which was reported as a Benign Mucinous cystadenoma in permanent section. One false po sitive case was reported as Serous Papillary Cystadenofibroma.

Margins

Evaluation of margins in resections is requested frequently. Designation of a close margin is tumor wit hin 5mm of the inked surgical margin.^[6] In oral cavity and oropharynx a 10 mm margin is considered more appr opriate^[7]. Biopsy material from surgical margins were received in 10 cases which included margins from compo site resection in oral malignancies, proximal resected margin from a case of below knee amputation, margins fro m pelvic wall in a pelvic excentration and proximal urethral margin in amputation of penis.

Out of these, 9 cases were reported as Negative margins implying no tumor infiltration and one case was found to contain tumor infiltration in a pelvic wall biopsy in a case of carcinoma cervix .

Intra operative diagnostic biopsies

In some cases when a clinically malignant lesion could not be diagnosed preoperatively using closed methods, an intra operative open biopsy of the lesion may be required. In such circumstances biosy material is s ent for frozen section to establish the malignancy, to plan the surgery or the representative nature of the lesion is decided by frozen section when further surgery is deferred. We have received material from 10 such cases which included oral growths, thyroid, soft tissue swellings from arm and retroperitoneum, lung, pancreas and bone tu mors. Out of these 10 cases 2 cases were reported as malignant lesions, one Squamous cell carcinoma of maxilla ry antrum and another as Osteosarcoma of Right femur. One case was reported as benign lesion, Neurofibroma of right arm. 2 cases were reported as inconclusive which were reported as Squamous cell carcinoma of lower a levelus and Schwannoma of retroperitoneum in permanent sections. One tongue lesion was reported as moderat e dysplastic change which was confirmed by permanent section. 2 cases were reported as negative for malignancy, one lung biopsy and a bone biopsy. One case was reported as Hashimotos thyroiditis. All these were confirm ed by permanent sections.

In our study the false negative diagnosis of tumor was found to be 1.01 % as compared to the 67.8 % in Zarbo et al study.^[8] We also found the false positive diagnosis to be 2.02 as compared to 11% in the above study though our sample size is smaller.

S.No	Tissue/Organ	Total Number R eported	Positive for Malignancy	Negative for Malignancy	False Po sitive	False Neg ative	Inconclusive
1	Lymph Nodes	47	9	36	1	1	0
2	Ovary	17	1	14	1	0	1
3	Margins	10	1	9	0	0	0
4	Deposits	8	4	4	0	0	0
5	Breast	7	2	4	0	0	1
6	Oropharynx	3	1	2	0	0	0
7	Soft Tissue	2	1	0	0	0	1
8	Bone	2	1	1	0	0	0
9	Pancreas	1	0	1	0	0	0
10	Thyroid	1	0	1	0	0	0
11	Lung	1	0	1	0	0	0

Table 2: Distribution of results (Fig 4)

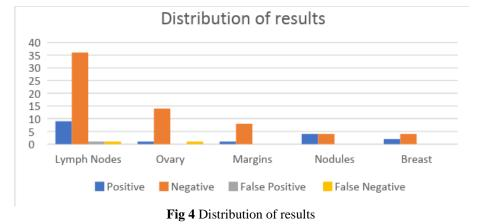

IV. Discussion

In our study we have found that the commonest request for frozen section is for lymph nodal status incl uding sentinel nodes(Fig 4 & Table 2). This is followed by ovarian lesions and margin status during surgical re moval of tumors. We found request for a intraoperative diagnosis is very uncommon.

The request for identification of nodal metastasis in sentinel nodes in a patient with an invasive breast c ancer is very useful in the decision making about the extent of the nodal dissection. The sentinel node biopsy all ows for the preservation of function without compromising the necessary staging information^[9].Patients with a p ositive sentinel node would require either a complete axillary dissection or radiation of the axilla.

In ovarian lesions the frozen section diagnosis helps the surgeon to perform lymph node dissection and other staging procedures when malignancy is confirmed.

Frozen sections are very useful in Head and neck malignancies as it is used for tumor diagnosis, nodal s tatus and margin status depending on the type of lesion.

Intraoperative immediate specimen evaluation helps to decide adequacy of resection, and to justify pro ceeding to an immediate wide resection and it also helps in deciding about neck dissection. Margin status evalua tion is very essential in these cases as a positive margin indicating tumor infiltration makes the surgeon to plan f or additional tissue excision. Approximately 75% of patients with surgical margins with tumor infiltration will e ither develop local recurrence or demonstrate residual disease upon reoperation.^[10]

In breast lesions which were inconclusive in fine needle aspiration cytology, frozen section is mandator y to plan and decide about the type and extent of surgery. It also helps to defer and avoid unwanted surgery in n on malignant conditions.

If patients who have already underwent major surgeries, develop any suspicious nodules in the vicinity of primary tumor, a frozen section helps to plan additional modalities of treatment including Chemotherapy and Radio therapy.

V. Conclusion

We found frozen section diagnosis a valuable and reliable procedure in oncological surgeries in reducin g unwanted surgeries and better treatment planning. The commonest request is for nodal status in breast and oro pharyngeal malignancies followed by primary tissue diagnosis of Ovarian lesions and breast lesions. The False positive and false negative reports are mostly due to inadequate history and technical difficulties which can be m inimised with better communication with the surgical team and improving quality control methods. Frozen secti on is now an integral part of Oncological surgeries and it reduces the delay in planning the treatment protocol. With good clinical details and Surgeon-Pathologist interaction the sensitivity of the procedure can be improved and will help the patient immensely.

References

- [1]. Jerome B Taxy, Aliya N Husain, Anthony G.Montag, Biopsy Interpretation: The Frozen Section; 2010;1;5-7
- [2]. AckermanLV,RamirezGA. The indications for and limitations of frozen section diagnosis. Br.J Surg 1959;46
- [3]. SchwartzGF,GiulianoAE,VeronesiU.Proceedings of the consensus conference on the role of sentinel lymph node biopsy in carcinoma of the Breast. Hum Pathol2002;33;579-589.
- [4]. CoffeyD,KaplanAL,RamzyI Intraoperative Consultation in Gynecologic Pathology.ArchPathol2005;129;1544-1557
- [5]. Holck S,Galatius H,Engel U et al.False -negative frozen section of sentinel lymph node biopsy for breast cancer.Breast.2004;13;42-48
- [6]. VilramB,StrongEW,Shaw JP. Failure at primary site following multimodalitytreatment in advanced head and neck cancer.Head Neck.1999;21;408-413
- [7]. Sutton DN, Brown JS, RogersSN The prognostic implications of the surgical margin. IntJ Oral Maxillofacial Surg. 2003;32;30-34.
- [8]. ZarboRJ,HoffmanGG,HowanitzPJ.Inter institutional comparison of frozen section consultation ArchPathol Lab Med 1991;1151187-1194.
- [9]. Vernesi U,PaganelliG,VialeG,et al .Arandomised comparison of sentinel node biopsy with routine axillary dissection in breast cancer. Engl.J.Med.2003;349;546-553.
- [10]. Spiro RH, Buillamondegui O, PulinoAF et al Pattern of invasion and margin assessment in patients with oral tongue cancer. Head Neck. 1999;5'103.
- [11]. Wright JR.The development of the frozen section technique, the evolution of surgical biopsy, and the origins of surgical pathology Bull Hist Med1985;59.
- [12]. HornRC.What can be expected of the surgical pathologist from frozen section examination SurgClinNorthAm 1962;42.

Dr. J.Sahayaraj "Study of intra operative frozen sections in an Oncopathology department." IOSR Journal of Dental and Medical Sciences (IOSR-JDMS) 17.3 (2018): 30-34.

DOI: 10.9790/0853-1703193034