# A Rare Case of Spontaneous Migration of Entreat Feeding Tube Causing Severe GI Bleeding

## Balamurugan Srinivasan, Srinivasan Ulagendraperumal, Sathishdevakumar, Naganathbabu O.L

Institute of Surgical Gastroenterology, Madras Medical College, Chennai, India. Corresponding author – BalaMurugan Srinivasan

**Abstract:**Esophagocoloplasty is a major surgery done for corrosive esophageal stricture. It is usually done with feeding jejunostomy for early enteral nutrition in the postoperative period. The common complications following esopghagocoloplasty are anastamotic stricture, adhesive obstruction, malnutrition and anemia. Here we present an unusual cause of lower gastro intestinal bleed Ina 14 year old boy who underwent esophagocoloplasty due to internal dislodgement and migration of enteral feeding tube, managed with relaparotomy and retrieval of tube

Date of Submission: 14-05-2018

Date of acceptance: 29-05-2018

## I. Introduction

Esophagocoloplasty is one of the major surgery done to bypass the corrosive esophageal stricture using colonic conduit. For early enteral feeding in a chronically malnourished patient feeding jejunostomy(FJ) is done either during esophagocoloplasty or before it. The FJ procedure can be associated with several mechanical complications like obstruction, displacement, misplacement, volvulus, kinking, coiling and migration apart from nutritional and metabolic complications. Among the mechanical complications, tube blockage and dislodgment are well known. The complication of tube dislodgmentfrequently occurs externally than migration internally. We describe a rare case of complete internal dislodgment and migration of the enteral feeding tube which was causing severe anemia and malnutrition which was diagnosed and retrieved by laparotomy.

#### **Case report**

A-14-year old boy presented to the emergency with complaints of excessive tiredness and dyspnea on exertion for the duration of 3 months with melena. He had undergone esophagocoloplasty for corrosive esophageal stricture with FJ 4 years back, at our institute. After the initial surgery, patient was taking oral diet with FJ tube for supplementary nutrition. He was discharged for domiciliary care on twelfth postoperative day. Then patient has lost to follow up for 3 years and for the past 3 months his tube was not seen. He was extensively evaluated in hematology department for anemia and was then referred to our department, he had been taking oral feeds with no history of dysphagia and was poorly built and malnourished with severe pallor.Abdominal examination revealed a midline scar. Skin around the FJ site was healed well and contracted.Per rectal examination revealed black tarry stools. Rest of the physical examination was unremarkable. There were no clinical signs of bowel obstruction or peritonitis.Blood investigations revealed severe anemia with hemoglobin of 3.9 mg/dl .Patient was immediately resuscitated with blood transfusion and evaluated for GI bleeding with UGI endoscopy which showed a stricture at oesphagocolonic anastomosis which was dilated and rest were normal. Colonoscopy also didn't show any findings. Since patient continued to lose blood, it was decided to take CT abdomen which showed a foreign body in right hypochondriumwith normal vessels without any site of bleeding. Patient was transfused 10 units of packed cell because of continuous blood loss and hence taken up for relaparotomyand found migrated feeding tube in the proximal ileum 100 cm from DJ flexure which was completely adherent to the wall. 1 cm longitudinal enterotomy was made and it was retrieved completely and closed with vicryl 2-0 in two layers. Since then patient started improving with hemoglobin maintained at 10 gm/dl, started on normal diet and passing normal yellow coloured stools.

## II. Discussion

FJ is usually done as a part of major upper gastrointestinal surgeries like oesophagocoloplasty for enteral feeding in earlypostoperative period. This is because early administration of enteral nutrition has several usefulness being more physiological. Tubes that are used for this purpose ranges from a simple nasogastric tube, Foley's catheter, mushroom tip catheter to special catheters based on operating surgeon's preference. We had preferred No. 12-Fr plasticsuction catheter in this patient. The usual complications of FJ include blockage of tube, peritubal leak, wound infection, intraperitoneal leak, intestinal obstruction, tube migration, tube dislodgment and fistulations.<sup>1-5</sup> The complication of tube dislodgmentinternally and complete intestinal migration is very rare and only a few case reports have been published on this topic till date that too causing severe GI bleeding causing 10 units transfusion is even more rare. To the best of our knowledge this is the first case to be reported. Complete enteral migration has been reported with a 28-F silicone catheter with a mushroom tip<sup>6</sup> and an 18-F Levine's tube<sup>7</sup>. In another report<sup>8</sup> 28-F Pezzer catheter was used in a male patient with carcinoma stomach and this catheter had migrated into theintestinal tract. In all these case reports<sup>6-8</sup>, it was expelled without any complications by 5, 20 and 18 days respectively. The possible explanation for complete migration in our case is the patient lost follow up and breakage of the anchoring stitch followed by the intestinal peristalsis caused entire tube migration. In our case, the patient had severe GI bleeding because the tube eroded the wall and with foreign body reaction it had become adherent to ileal wall which was in contrast to most studies in which it usually gets expelled spontaneously. We report this case to increase the awareness regarding this rare complication of FJ tubecausing malnutrition and GI bleeding.

# Comparison of our present case with previous published reports on this topic is summarized in Table 2.<sup>6-8,</sup>

Tuble 1. Summary of reported cuses of complete enterin migration of 15 tubles					
Study (Year) Gender	Age (Years)	Diagnosis tube Method	Type of FJ F days*	Retrieval	No. of
Polychronidis et al (2003)₅	65/M	Advanced gastric carcinoma	28-F Mushroom tip	Spontaneous	5
Bose et al (2005)7	18/M	Corrosive poisoning	18-F Levin tube	e Spontaneous	20
Ozben et al (2011) <b></b> ଃ	65/M	Advanced gastric Carcinoma	28 F Pelzer	Colonoscopy facilitation	18
Tiwari et al (2011)11	52/F	Advanced Gastric carcinoma	18-F Foley's catheter	Neither passed/retrieved	Expired 18th
day	Ň	Sastric careinoma	Califeren	passediretteved	101
Present case	14/M	corrosive stricture	14-F suction tube	e relaparotomy	90

Table 1: Summary of reported cases of complete enteral migration of FJ tubes

Fixing the tube secured to the skin, special gauze and tape stabilization, usage of retention disk externally and usage of retention ring over the foley's catheter, are all the means of preventing tube migration <sup>5-</sup> <sup>9</sup>. Also, patientswho are with FJ tube and discharged for the domiciliary care should be taught not only about the nutritional aspects but also regarding FJ tube care and its complications. Patients must be educated to report early when they notice break in anchoring suture or decrease in length of tube to prevent this disaster.<sup>5</sup> Most of the cases are managed conservatively with close observation both clinically and radiologically to see for its progress as well as any development of complications. Surgical or endoscopic means of removal are usually warranted when there is no progress or any complications like obstruction, perforation or fistula development which are usually very rare <sup>8,10,11</sup> with bleeding being the most rare complication as seen in our case

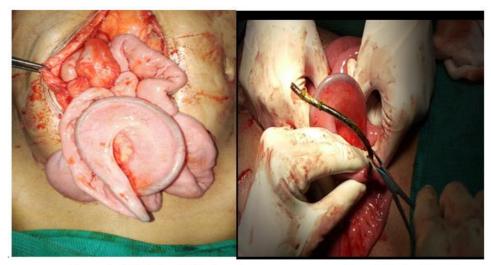

Figure 1 - FJ tube inside the bowel

Figure 2- tube retrieval

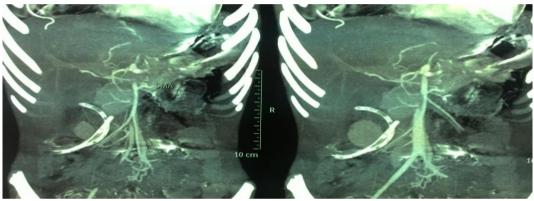

Figure 3 - CT film showing the foreign body

#### References

- [1]. Couper G. Jejunostomy after oesophagectomy: areview of evidence and current practice. Proc NutrSoc 2011;70:316-20.
- [2]. Gupta V. Benefits versus risks: a prospective audit.Feedingjejunostomy during esophagectomy.World J Surg 2009;33:1432-8.
- [3]. Tapia J, Murguia R, Garcia G, de losMonterosPE, Onate E. Jejunostomy: techniques, indications, and complications. World J Surg 1999;23:596-602.
- [4]. Liao GS, Hsieh HF, Wu MH, Chen TW, Yu JC, LiuYC. Knot formation in the feeding jejunostomytube: a case report and review of the literature. World J Gastroenterol 2007;13:973-4.
- [5]. Cassaday M, Kadakia SC, Yamamoto K, Parker A.Foley feeding catheter migration into the smallbowel. J ClinGastroenterol 1992;15:242-4.
- [6]. Polychronidis A, Karayiannakis AJ, PerenteS,Botatis S, Simopoulos C. Enteral migration of aPezzer tube after a feeding jejunostomy: report of acase. Surg Today 2003;33:620-2.
- Bose AC, Shankar RR, Kate V, AnanthakrishnanN.Spontaneousantegrade enteral migration offeedingjejunostomy tube. Indian J Gastroenterol2005;24:74.
- [8]. Ozben V, Karatas A, Atasoy D, Simsek A, SarigülR, Tortum OB. A rare complication of jejunostomytube: Enteral migration. Turk J Gastroenterol 2011;22:83-5.
- [9]. Kadakia SC, Cassaday M, Shaffer RT. Prospectiveevaluation of Foley catheter as a replacementgastrostomy tube. Am J Gastroenterol1992;87:1594-7.
- [10]. Kamar M, Bar-Dayan A, Zmora O, Ayalon A. Smallbowel obstruction from a dislodged feeding tube. Age Ageing 2004;33:81-2.
  [11]. Tiwari S, Ganguly M. Spontaneous enteral migration of feeding jejunostomytube : report of acase. Surgical clinics of India.
- 2011;1(1); Available
- [12]. At URL: http://www.surgicalclinicsofindia.com/articles/1/1/spontaneous-enteral-migration.html. Accessed on November 30,2012.

BalaMurugan Srinivasan "A Rare Case of Spontaneous Migration of Entreat Feeding Tube Causing Severe GI Bleeding."IOSR Journal of Dental and Medical Sciences (IOSR-JDMS), vol. 17, no. 5, 2018, pp 69-71.

DOI: 10.9790/0853-1705146971