Lumbosacral transitional vertebra: Prevalence and its impact on transitional and adjacent lumbar discs

Dr. Jenikar P¹, Dr. Viswa Chaitanya C², Dr. R. Ramesh Kumar³, Dr. B. Mallikarjunappa⁴

¹(Assistant Professor, Department of Radio diagnosis & Imaging, PES Institute of medical sciences and research, Kuppam, Chittoor, Andhra Pradesh, India- 517425.)

²(Postgraduate, Department of Radio diagnosis & Imaging, PES Institute of medical sciences and research,

Kuppam, Chittoor, Andhra Pradesh, India- 517425.)

³(Professor & HOD, Department of Radio diagnosis & Imaging, PES Institute of medical sciences and

research, Kuppam, Chittoor, Andhra Pradesh, India- 517425.)

⁴(Professor, Department of Radio diagnosis & Imaging, PES Institute of medical sciences and research,

Kuppam, Chittoor, Andhra Pradesh, India- 517425.) Corresponding Author: Dr. Viswa Chaitanya C

Abstract: Background: Lumbosacral transitional vertebra (LSTV) is a common congenital anomaly seen in lumbosacral spine. LSTVs include sacralization of the lowest lumbar vertebral body and lumbarization of the uppermost sacral segment. LSTV has been shown to be protective for disc degeneration at the transitional segment, but the adjacent cephalad segment is prone to greater disc degeneration. Materials and methods: A retrospective observational study was done to know of prevalence of LSTV; LSTV subjects were categorized into sacralized L5 [n=83] and lumbarized S1 [n=19] groups and to compare the discal changes between these two cases groups with control group [n=186] at transitional and above three cephalad discs. Discal changes were evaluated using Pfirrmann grading system, presence of annular fissure, symmetric bulging disc, asymmetric bulging disc, protrusion, extrusion and effective canal stenosis. Results: Prevalence of LSTV was about 16.6%. Sacralization of L5 showed a protective effect at L5-S1 disc level with many parameters showing high levels of significance [p<0.001]. Significantly higher frequency of subjects showed findings associated with degeneration in sacralized L5 cases when compared to control groups, in above three cephalad discs with varying levels of significance [p=0.034 to p<0.001]. Lumbarized S1 subjects also showed significantly higher frequency of degeneration at L5-S1 disc level among various parameters [p=0.048 to p<0.001]. Lumbarization of S1 was protective for higher Pfirrmann grade at L3-4 disc level [p<0.001]. Conclusion: Sacralization of L5 protects the disc at the transitional L5-S1 level and predisposes not only the immediate cephalad disc, but also two more adjacent cephalad discs to greater degeneration. Significantly higher frequency of degeneration was also seen at L5-S1 disc level in lumbarized S1 subjects, but these findings along with findings at adjacent two more cephalad segments require further confirmation in a larger study.

Keywords: Lumbosacral transitional vertebra, sacralization of L5, lumbarization of S1

Date of Submission: 03-08-2019 Date of acceptance: 19-08-2019

I. Introduction

Lumbosacral transitional vertebra (LSTV) is a common congenital anomaly seen in lumbosacral spine. LSTVs include sacralization of the lowest lumbar vertebral body and lumbarization of the uppermost sacral segment. Mario Bertolotti first described the morphologic characteristics of LSTV and its association with low back pain in 1917, and this association has been termed Bertolotti syndrome ^[1]. Some studies have suggested that LSTV was not associated with low back pain^[2,3,4], but the findings of other studies indicated an association of low back pain with LSTV ^[1,5-12]. Studies have demonstrated that LSTV is protective for disc degeneration at the transitional segment, but the adjacent cephalad segment is prone to greater disc degeneration ^[3,13-17]. This MRI based study is taken up to find prevalence of LSTV, evaluate the discal changes at transitional and adjacent three cephalad segments in LSTV subjects and control group. To the author's knowledge no prior study has evaluated discal changes separately at transitional level in sacralized L5 and lumbarized S1 subjects and adjacent three cephalad discs in LSTV subjects.

II. Materials And Methods

A retrospective, observational study was done on subjects who underwent MRI evaluation of lumbar spine for low back pain with or without radiating pain, from January 2018 to June 2019. Out of 1108 subjects who underwent MRI lumbar spine study during this period, 184 subjects had lumbosacral transitional vertebra. Prevalence was calculated based on this data. After calculating the prevalence, subjects were divided into two groups- case group with LSTV and control group (matched for age and gender) without LSTV.

The following exclusion criteria was applied for selection of case and control subjects

-age > 50 yrs (to exclude age related degeneration ^[3])

-alignment abnormalities -retrolisthesis/anterolisthesis

- -infective spondylodiscitis
- -tumors in spine
- -history of trauma / compression fractures
- -history of prior lumbar spine surgery
- -primary bony canal stenosis
- -spina bifida

Sample size:

102 subjects with lumbosacral transitional vertebra met the study requirement criteria. Control group consisted of 186 subjects without lumbosacral transitional vertebra.

MRI imaging protocol:

All subjects were imaged in 1.5 T General Electric Signa Explorer MRI machine with same protocol comprising of following sequences.

Whole spine localizer with T2-weighted sagittal fast spin echo (FSE) sequence

Lumbar spine evaluation with -sagittal T1-weighted and T2-weighted FSE sequences

-sagittal and coronal short-tau inversion recovery (STIR) sequences

-axial T1-weighted and T2-weighted FSE sequences.

Identification of lumbosacral transitional vertebra

Lumbosacral transitional vertebra was identified by counting vertebrae in caudad direction from C2 vertebra. Hypertrophied transverse process of L5 was identified to categorize subjects as sacralized L5. Castellvi classification ^[13] was used to classify sacralized L5 vertebrae into four types. Lumbarized S1 was identified when first sacral vertebra was seen separate from rest of the sacrum.

Discal changes:

Discal changes were observed at transitional level (L5-S1 in case of sacralized L5 and S1-2 in case of lumbarized S1) and above three lumbar discs (L2-3, L3-4, L4-5 in case of sacralized L5 and L3-4, L4-5 and L5-S1). These changes were compared with findings at respective disc levels in control group.

At each level, disc was evaluated under the following:

Disc degeneration was classified using Pfirrmann grading system^[18] into five grades.

Presence of annular fissure, symmetric bulging disc, asymmetric bulging disc, protrusion and extrusion was documented as per the Lumbar spine 2.0 nomenclature classification^[19].

AP dimension of the central spinal canal was measured in sagittal T2 weighted image and subjects with less than 12 mm were included under patients with effective central canal stenosis.

Statistical analysis:

Statistical analysis was performed using the STATA software (version 14). Categorical variables were entered as percentages. A chi-square test was used for statistical comparison between categorical variables of cases and controls. A p value of less than .05 was defined as statistically significant.

III. Results

Prevalence:

Table 1 showing overall prevalence of types of LSTV in men and women [out of 1108 subjects].

| | Men | Women | Total |
|---------------------|-------------|--------------|--------------|
| | Frequency | Frequency | Frequency |
| | (percentage | (percentage) | (percentage) |
| Sacralization of L5 | 65 (5.86%) | 76 (6.86%) | 141 (12.72%) |
| Lumbarization of S1 | 28 (2.53%) | 15 (1.35%) | 43 (3.88%) |
| Total LSTV | 93 (8.39%) | 91 (8.21%) | 184 (16.6%) |

Case control study proper:

Out of the 102 subjects in case group, 83 subjects had sacralization of L5 vertebra (39 men and 44 women, mean age 37.26 years) and 19 subjects (12 men and 7 women, mean age of 36.5 years) had lumbarization of S1 vertebra. Control group consisted of 186 subjects (90 men, 96 women; mean age 37.12 years) without lumbosacral transitional vertebra.

Castellvi classification was used to classify the 83 subjects with sacralized L5 into four types as shown in following table 2.

| Type of sacral | ized L5 | Frequency | Percentage |
|----------------|-----------------|-----------|------------|
| Type I | Unilateral Ia | 3 | 3.61 |
| | Bilateral Ib | - | - |
| Type II | Unilateral IIa | 7 | 8.43 |
| | Bilateral IIb | 21 | 25.3 |
| Type III | Unilateral IIIa | 2 | 2.41 |
| | Bilateral IIIb | 48 | 57.83 |
| Type IV | | 2 | 2.41 |
| Total | | 83 | 100 |

 Table 2 showing frequency of Castellvi types of sacralized L5

Comparison of sacralized L5 subjects with control subjects:

Table 3 showing frequency of Pfirrmann grades for disc degeneration at various disc levels in sacralized L5

| cases | | | | | |
|------------|----------------|------------------|-------------------|----------|---|
| Disc level | Frequency of I | Pfirrmann gradin | g in sacralized L | .5 cases | |
| | Ι | II | III | IV | V |
| L5-S1 | 0 | 82 | 1 | 0 | 0 |
| L4-5 | 0 | 31 | 43 | 9 | 0 |
| L3-4 | 2 | 55 | 24 | 2 | 0 |
| L2-3 | 3 | 65 | 13 | 2 | 0 |

Table 4 showing frequency of Pfirrmann grades for disc degeneration at various disc levels in controls.

| | Disc level | vel Frequency of Pfirrmann grading in controls | | | | | |
|---|------------|--|-----|-----|----|---|--|
| ſ | | Ι | II | III | IV | V | |
| ĺ | L5-S1 | 0 | 103 | 83 | 0 | 0 | |
| | L4-5 | 0 | 101 | 85 | 0 | 0 | |
| ſ | L3-4 | 3 | 142 | 41 | 0 | 0 | |
| | L2-3 | 11 | 164 | 11 | 0 | 0 | |

Pfirrmann grade comparison between sacralized L5 and controls at various disc levels 100% 90% 80% 70% 60% 50% 164 82 65 40% 142 55 30% 103 101 20% 31 10% 0% controls controls cases controls cases cases cases controls L5-S1 L4-5 L3-4 L2-3

Graph 1 showing comparison of frequency of Pfirrmann grades for disc degeneration at various disc levels between sacralized L5 group and control group.

L5-S1 disc level:

Qualitative assessment of disc height at L5-S1 was done in sacralized L5 cases by comparing with adjacent discs and all the subjects showed reduced height at this level.

Table 5 showing comparison of discal changes at L5-S1 disc level between sacralized L5 subjects and controls

| L5-S1 disc level | Sacralized L5 Cases | | Controls | | p value | Odds ratio |
|-------------------------|---------------------|------------|-----------|------------|---------|------------|
| | Frequency | Percentage | Frequency | Percentage | | |
| Pfirrmann grade III | 1 | 1.2 | 83 | 44.62 | < 0.001 | 0.151 |
| Annular fissure | 0 | 0 | 54 | 29.03 | < 0.001 | - |
| Symmetric bulging disc | 0 | 0 | 147 | 79.03 | < 0.001 | - |
| Asymmetric bulging disc | - | - | - | - | - | - |
| Protrusion | 2 | 2.41 | 58 | 31.18 | < 0.001 | 0.054 |

L4-5 disc level:

 Table 6 showing comparison of discal changes at L4-5 disc level between sacralized L5 subjects and controls

| L4-5 disc level | Sacralized L5 (| Lases | Controls | | p value | Odds ratio |
|---|-----------------|------------|-----------|------------|---------|------------|
| | Frequency | Percentage | Frequency | Percentage | | |
| Pfirrmann grade III | 43 | 51.81 | 85 | 45.70 | NS | - |
| Pfirrmann grade>II (grade III and IV) | 52 | 62.65 | 85 | 45.70 | 0.010 | 1.993 |
| Annular fissure | 19 | 22.89 | 45 | 24.19 | NS | - |
| Symmetric bulging disc | 82 | 98.80 | 170 | 91.40 | 0.021 | 8.658 |
| Asymmetric bulging disc | - | - | - | - | - | - |
| Protrusion | 48 | 57.83 | 94 | 50.54 | NS | - |
| Extrusion | 3 | 3.61 | 5 | 2.69 | NS | - |
| Effective central spinal canal stenosis | 28 | 33.73 | 40 | 21.51 | 0.033 | 1.858 |

NS- not significant

L3-4 disc level:

 Table 7 showing comparison of discal changes at L3-4 disc level between sacralized L5 subjects and controls

| L3-4 disc level | Sacralized L5 Ca | ases | Controls | | p value | Odds ratio |
|--------------------------------|------------------|------------|-----------|------------|---------|------------|
| | Frequency | Percentage | Frequency | Percentage | | |
| Pfirrmann grade III | 24 | 28.92 | 41 | 22.04 | NS | 1.438 |
| Pfirrmann grade>II (grade III | 26 | 31.33 | 41 | 22.04 | NS | 1.613 |
| and IV) | | | | | | |
| Annular fissure | 11 | 13.25 | 0 | 0.00 | < 0.001 | - |
| Symmetric bulging disc | 72 | 86.75 | 57 | 30.65 | < 0.001 | 14.81 |
| Asymmetric bulging disc | 3 | 3.61 | 6 | 3.23 | NS | - |
| Protrusion | 23 | 27.71 | 24 | 12.90 | 0.003 | 2.587 |
| Extrusion | 7 | 8.43 | 0 | 0.00 | < 0.001 | - |
| Effective central spinal canal | 2 | 2.41 | 0 | 0 | 0.034 | - |

DOI: 10.9790/0853-1808090108

| stenosis | | | |
|----------|--|--|--|

L2-3 disc level:

Table 8 showing comparison of discal changes at L2-3 disc level between sacralized L5 subjects and controls

| L2-3 disc level | Sacralized L5 | Cases | Controls | | p value | Odds ratio |
|--------------------------------|---------------|------------|-----------|------------|---------|------------|
| | Frequency | Percentage | Frequency | Percentage | | |
| Pfirrmann grade III | 13 | 15.66 | 11 | 5.91 | 0.010 | 2.954 |
| Pfirrmann grade>II (grade | 15 | 18.07 | 11 | 5.91 | 0.002 | 3.509 |
| III and IV) | | | | | | |
| Annular fissure | 3 | 3.61 | 0 | 0.00 | 0.009 | - |
| Symmetric bulging disc | 30 | 36.14 | 14 | 7.53 | < 0.001 | 6.954 |
| Asymmetric bulging disc | 2 | 2.41 | 3 | 1.61 | NS | - |
| Protrusion | 8 | 9.64 | 9 | 4.84 | NS | - |
| Extrusion | - | - | - | - | - | - |
| Effective central spinal canal | - | - | - | - | - | - |
| stenosis | | | | | | |

Comparison of lumbarized S1 subjects with control subjects:

 Table 9 showing frequency of Pfirrmann grades for disc degeneration at various disc levels in lumbarized S1

| case | es. | |
|------|-----|---|
| 11 | • | 1 |

| Disc level | Frequency of I | Frequency of Pfirrmann grading in lumbarized S1 cases | | | | |
|------------|----------------|---|-----|----|---|--|
| | Ι | II | III | IV | V | |
| S1-2 | 0 | 15 | 4 | 0 | 0 | |
| L5-S1 | 0 | 5 | 13 | 1 | 0 | |
| L4-5 | 0 | 13 | 6 | 0 | 0 | |
| L3-4 | 0 | 19 | 0 | 0 | 0 | |

Graph 2 showing comparison of frequency of Pfirrmann grades for disc degeneration at various disc levels between lumbarized S1 group and control group.

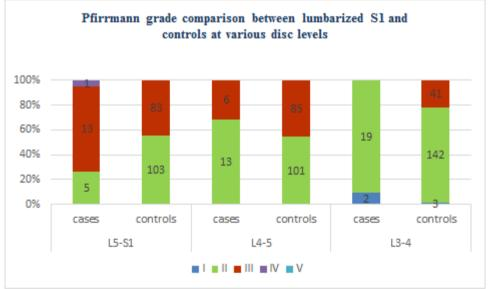

S1-2 disc level:

Table 10 showing discal changes at S1-2 disc level in lumbarized S1 cases.

| S1-2 level | Frequency | Percentage |
|--------------------------------|-----------|------------|
| Pfirrmann grade II | 15 | 78.95 |
| Pfirrmann grade III | 4 | 21.05 |
| Annular fissure | 0 | 0 |
| Symmetric bulging disc | 2 | 10.52 |
| Asymmetric disc bulge | 1 | 5.26 |
| Protrusion | 1 | 5.26 |
| Extrusion | 0 | 0 |
| Effective central spinal canal | 1 | 5.26 |
| stenosis | | |

L5-S1 disc level:

Table 11 showing comparison of discal changes at L5-S1 disc level between lumbarized S1 subjects and

| | | contr | OIS | | | |
|---|---------------------|------------|-----------|------------|---------|------------|
| L5-S1 disc level | Lumbarized S1 Cases | | Controls | | p value | Odds ratio |
| | Frequency | Percentage | Frequency | Percentage | | |
| Pfirrmann grade III | 13 | 68.42 | 83 | 44.62 | 0.048 | 2.688 |
| Annular fissure | 4 | 21.05 | 54 | 29.03 | NS | - |
| Symmetric bulging disc | 19 | 100 | 147 | 79.03 | 0.027 | - |
| Asymmetric bulging disc | - | - | - | - | - | - |
| Protrusion | 1 | 5.26 | 58 | 31.18 | 0.017 | 0.122 |
| Extrusion | 0 | 0 | 3 | 1.61 | NS | - |
| Effective central spinal canal stenosis | 8 | 42.11 | 18 | 9.68 | < 0.001 | 6.787 |

L4-5 disc level:

Table 12 showing comparison of discal changes at L4-5 disc level between lumbarized S1 subjects and controls

| L4-5 disc level | Lumbarized S1 Cases | | Controls | | p value | Odds ratio |
|---|---------------------|------------|-----------|------------|---------|------------|
| | Frequency | Percentage | Frequency | Percentage | | |
| Pfirrmann grade III | 6 | 31.58 | 85 | 45.70 | NS | - |
| Annular fissure | 1 | 5.26 | 45 | 24.19 | NS | - |
| Symmetric bulging disc | 16 | 84.21 | 170 | 91.4 | NS | - |
| Asymmetric bulging disc | - | - | - | - | - | - |
| Protrusion | 7 | 36.84 | 94 | 50.54 | NS | - |
| Extrusion | 3 | 15.79 | 3 | 1.61 | < 0.001 | 11.437 |
| Effective central spinal canal stenosis | 2 | 10.52 | 40 | 21.50 | NS | - |
| | | | | | | |

L3-4 disc level:

 Table 13 showing comparison of discal changes at L3-4 disc level between lumbarized S1 subjects and controls

| L3-4 disc level | Lumbarized S1 Cases | | Controls | | p value | Odds ratio |
|--------------------------------|---------------------|------------|-----------|------------|---------|------------|
| | Frequency | Percentage | Frequency | Percentage | | |
| Pfirrmann grade III | 0 | 0 | 41 | 22.04 | < 0.001 | - |
| Annular fissure | 1 | 5.26 | 0 | 0 | 0.002 | - |
| Symmetric bulging disc | 9 | 47.37 | 57 | 30.64 | NS | - |
| Asymmetric bulging disc | 0 | - | 6 | 3.22 | NS | - |
| Protrusion | 7 | 36.84 | 24 | 12.90 | 0.006 | 3.93 |
| Extrusion | - | - | - | - | - | - |
| Effective central spinal canal | - | - | - | - | - | - |
| stenosis | | | | | | |

IV. Discussion

Lumbosacral transitional vertebra showed a varied prevalence of 7% to 36% among several studies ^[3,8,12,14-16,20-22]. Present study showed LSTV prevalence of about 16.6%; prevalence of sacralization of L5 was higher than that of lumbarization of S1 [12.72% vs. 3.88%].

Our study evaluated the relationship between LSTV and disc degeneration at the transitional level and at the adjacent three cephalad discs. In the current study, both the case and control groups showed less percentage of subjects with Pfirrmann grade IV and no subjects with Pfirrmann grade V. This could be probably due to exclusion criteria of age>50 yrs and alignment abnormalities employed in selection of cases and controls.

Comparison of sacralized L5 cases with controls:

Sacralization of L5 showed a protective effect at L5-S1 disc level; only 1 subject had Pfirrmann grade III change [p <0.001]; 2 subjects had disc protrusion [p <0.001] and no subject had annular fissure or symmetric bulging disc [p <0.001]. Our findings of smaller disc heights at the transitional L5-S1 disc level is in concordance with other studies ^[23-25].

Sacralized L5 subjects showed higher Pfirrmann grade of degeneration at L4-5 disc level [grades III and IV cumulatively] and at L2-3 level [grade III as well as grades III and IV cumulatively]. No significant difference was observed in Pfirrmann grade at L3-4 disc level between cases and controls.

When compared to controls, sacralized L5 subjects showed higher percentage of subjects with symmetric bulging disc [p=0.021] and effective central spinal canal stenosis [p=0.033] at L4-5 disc level without any significant difference in percentage of subjects with annular fissure, protrusion or extrusion.

Significantly higher percentage of subjects in sacralized L5 group had findings of annular fissure [p<0.001], symmetric bulging disc [p<0.001], protrusion [p=0.003], extrusion [p<0.001] and effective canal

stenosis [p=0.034] when compared with that of control group. There was also significantly higher percentage of annular fissure [p=0.009] and symmetric bulging discs [p<0.001] at L2-3 level compared to control group.

According to the above data, there is a protective effect of the sacralized L5 vertebra on the disc at the transitional L5-S1 disc level and a greater prevalence of degeneration in the adjacent discs compared to control group. High levels of significance [p<0.001] was seen for the protective effect at L5-S1 disc level in sacralized L5 patients, probably due to higher percentage of patients with Castellvi type IIIb. The greater the osseous bridging at the transitional level, the more the transitional disc is protected from degeneration^[17]. The mobility and stress of the lumbar spine is then transferred to the adjacent cephalad segment resulting in more degeneration at this level; this finding is similar to previously done studies ^[3,13-17]. In addition, current study shows that significant degeneration is also seen in certain parameters in two more cephalad discs and not just the immediate cephalad disc, as discussed above.

Knowledge of the transitional anatomy should be taken into consideration by surgeons when performing fusion surgery, because this could impact the selection of levels as well as the biomechanics of fusion or disc replacement. For example, greater research needs to be done in evaluating the performance and life of a total disc replacement at the high-stress zone of a cephalad adjacent segment to a transitional segment in patients with sacralization of $L5^{[17]}$.

Comparison of lumbarized S1 cases with controls:

At L5-S1 disc level, lumbarized S1 cases showed higher frequency of subjects with Pfirrmann grade III degeneration [p=0.048], symmetric bulging disc [p=0.027] and effective central spinal canal stenosis [p<0.001] compared to that of controls. But, lumbarized S1 cases showed significantly lesser frequency of subjects with protrusion [p=0.017] compared to that of controls.

At L4-5 disc level, no significant difference was found between cases and controls, except in parameter of extrusion, wherein cases showed significantly higher percentage [p<0.001] than that in controls.

At L3-4 disc level, lumbarized S1 cases showed higher frequency of subjects with annular fissure [p=0.002] and protrusion [p=0.006] compared to that of controls. Lumbarization of S1 was protective for higher Pfirrmann grade at this level [p<0.001].

S1-2 disc level in lumbarized S1 subjects could not be compared with that of control group, as a small rudimentary to absent disc was seen in control subjects. No bulging disc / herniated disc was seen in control group at S1-2 level. Whether S1-2 level in lumbarized S1 group can be compared with L5-S1 level in control group, as these levels are the caudal most mobile segments in these respective groups, needs to be answered.

One limitation of our study is that the degenerative changes were not evaluated under subtypes of sacralized L5, as the sample was small in subjects with Castellvi type I, type IIa, type IIIa and type IV sacralized L5. The interreader reliability of the different parameters was not evaluated as part of this study. In case of Pfirrmann classification, interreader agreement was already shown ^[18]. Another limitation of our study is the small sample size [n=19] of subjects with lumbarization of S1. These findings need to be further evaluated in larger sample size of subjects with lumbarization of S1 for confirmation.

V. Conclusion

In conclusion, sacralization of L5 protects the disc at the transitional L5-S1 level and predisposes not only the immediate cephalad disc, but also two more adjacent cephalad discs to greater degeneration. Significantly higher frequency of degeneration was also seen at L5-S1 disc level in lumbarized S1 subjects, but these findings along with findings at adjacent two more cephalad segments require further confirmation in a larger study.

Acknowledgement

The authors are grateful to the faculty, technologists and non-teaching personnel of Department of Radio diagnosis & Imaging, Dr. H. R. Krishna Rao, Dean & Principal and Dr. Venugopala Rao Taneeru, Medical Superintendent, PES institute of medical sciences and research for their support in academics and research.

References

- Quinlan JF, Duke D, Eustace S. Bertolotti's syndrome. A cause of back pain in young people. J Bone Joint Surg Br. 2006 Sep;88(9):1183-6.
- [2]. Tini PG, Wieser C, Zinn WM. The transitional vertebra of the lumbosacral spine: its radiological classification, incidence, prevalence, and clinical significance. Rheumatol Rehabil. 1977 Aug;16(3):180-5.
- [3]. Luoma K, Vehmas T, Raininko R, Luukkonen R, Riihimäki H. Lumbosacral transitional vertebra: relation to disc degeneration and low back pain. Spine (Phila Pa 1976). 2004 Jan 15;29(2):200-5.
- [4]. Seçer M, Muradov JM, Dalgiç A. Evaluation of congenital lumbosacral malformations and neurological findings in patients with low back pain. Turk Neurosurg. 2009 Apr;19(2):145-8.

- [5]. Dai L. Lumbosacral transitional vertebrae and low back pain. Bull Hosp Jt Dis. 1999;58(4):191-3.
- [6]. Otani K, Konno S, Kikuchi S. Lumbosacral transitional vertebrae and nerve-root symptoms. J Bone Joint Surg Br. 2001 Nov;83(8):1137-40.
- [7]. Taskaynatan MA, Izci Y, Ozgul A, Hazneci B, Dursun H, Kalyon TA. Clinical significance of congenital lumbosacral malformations in young male population with prolonged low back pain. Spine (Phila Pa 1976). 2005 Apr 15;30(8):E210-3.
- [8]. Nardo L, Alizai H, Virayavanich W, et al. Lumbosacral transitional vertebrae: association with low back pain. Radiology 2012;265: 497–503.
- [9]. Tang M, Yang XF, Yang SW, Han P, Ma YM, Yu H, Zhu B. Lumbosacral transitional vertebra in a population-based study of 5860 individuals: prevalence and relationship to low back pain. Eur J Radiol. 2014 Sep;83(9):1679-82.
- [10]. Shaikh A, Khan SA, Hussain M, Soomro S, Adel H, Adil SO, Huda F, Khanzada U. Prevalence of Lumbosacral Transitional Vertebra in Individuals with Low Back Pain: Evaluation Using Plain Radiography and Magnetic Resonance Imaging. Asian Spine J. 2017 Dec;11(6):892-897.
- [11]. Gopalan B, Yerramshetty JS. Lumbosacral Transitional Vertebra-Related Low Back Pain: Resolving the Controversy. Asian Spine J. 2018 Jun;12(3):407-415.
- [12]. Ravikanth R, Majumdar P. Bertolotti's syndrome in low-backache population: Classification and imaging findings. Ci Ji Yi Xue Za Zhi. 2019 Apr-Jun;31(2):90-95.
- [13]. Castellvi AE, Goldstein LA, Chan DP. Lumbosacral transitional vertebrae and their relationship with lumbar extradural defects. Spine (Phila Pa 1976). 1984 Jul-Aug;9(5):493-5.
- [14]. Vergauwen S, Parizel PM, van Breusegem L, et al. Distribution and incidence of degenerative spine changes in patients with a lumbosacral transitional vertebra. Eur Spine J 1997;6:168–72.
- [15]. Aihara T, Takahashi K, Ogasawara A, Itadera E, Ono Y, Moriya H. Intervertebral disc degeneration associated with lumbosacral transitional vertebrae: a clinical and anatomical study. J Bone Joint Surg Br. 2005 May;87(5):687-91.
- [16]. Sekharappa V, Amritanand R, Krishnan V, David KS. Lumbosacral transition vertebra: prevalence and its significance. Asian Spine J. 2014 Feb;8(1):51-8.
- [17]. Farshad-Amacker NA, Herzog RJ, Hughes AP, Aichmair A, Farshad M. Associations between lumbosacral transitional anatomy types and degeneration at the transitional and adjacent segments. Spine J. 2015 Jun 1;15(6):1210-6.
- [18]. Pfirrmann CW, Metzdorf A, Zanetti M, Hodler J, Boos N. Magnetic resonance classification of lumbar intervertebral disc degeneration. Spine (Phila Pa 1976). 2001 Sep 1;26(17):1873-8.
- [19]. Fardon DF, Williams AL, Dohring EJ, Murtagh FR, Gabriel Rothman SL, Sze GK. Lumbar disc nomenclature: version 2.0: Recommendations of the combined task forces of the North American Spine Society, the American Society of Spine Radiology and the American Society of Neuroradiology. Spine J. 2014 Nov 1;14(11):2525-45.
- [20]. Delport EG, Cucuzzella TR, Kim N, et al. Lumbosacral transitional vertebrae: incidence in a consecutive patient series. Pain Physician 2006;9:53–6.
- [21]. Oyinloye OI, Abdulkadir AY, Babalola OM. Incidence and patterns of lumbosacral transitional vertebrae, in patients with low backpain in a Nigerian hospital. Nig Q J Hosp Med 2009;19:95–9.
- [22]. Apazidis A, Ricart PA, Diefenbach CM, Spivak JM. The prevalence of transitional vertebrae in the lumbar spine. Spine J 2011;11: 858–62.
- [23]. Nicholson AA, Roberts GM, Williams LA. The measured height of the lumbosacral disc in patients with and without transitional vertebrae. Br J Radiol. 1988 Jun;61(726):454-5.
- [24]. Hsieh CY, Vanderford JD, Moreau SR, Prong T. Lumbosacral transitional segments: classification, prevalence, and effect on disk height. J Manipulative Physiol Ther. 2000 Sep;23(7):483-9.
- [25]. Mahato NK. Disc spaces, vertebral dimensions, and angle values at the lumbar region: a radioanatomical perspective in spines with L5-S1 transitions: clinical article. J Neurosurg Spine. 2011 Oct;15(4):371-9.

Dr. Viswa Chaitanya C. " Lumbosacral transitional vertebra: Prevalence and its impact on transitional and adjacent lumbar discs." IOSR Journal of Dental and Medical Sciences (IOSR-JDMS), vol. 18, no. 8, 2019, pp 01-08.