Occurrence of Complete Ossification of the Superior Transverse Scapular Ligament

Margaret Chinnappan¹, K.Y.Manjunath².

¹Associate Professor, Dept of Anatomy, Tanjore Medical College, Tanjore, Tamil Nadu ²Professor, Dept of Anatomy, (Rtd) Annapoorna Medical College, Sankari Main Road, Periyaseeragapadi, Salem-636008 Corresponding Author: Margaret Chinnappan,

Abstract: The lateral end of the upper border of the scapula is charecterised by a notch which is bridged by the superior transverse scapular ligament (STSL), converting it into a foramen the 'suprascapular foramen' which gives passage to the suprascapular nerve through the foramen and the suprascapular vessels pass above the STSL. Sometimes the STSL may undergo ossification resulting in a bony foramen. The bony suprascapular foramen can be very narrow at times leading to compression of the suprascapular nerve resulting in the 'suprascapular nerve entrapment syndrome'. The ossification STSL has been reported in literature in varying frequency. In the present study a collection of 208 scapulae were examined for the frequency of occurrence in the local population. Ossification of the STSL was found in 03.85% of the scapulae.

The knowledge of the occurrence of STSL is important for the orthopaedician while dealing with cases presenting with pain in the shoulder region.

Key words: shoulder joint, scapula, suprascapular nerve, nerve compression

Date of Submission: 14-01-2020 Date of Acceptance: 30-01-2020

I. Introduction:

The upper border of the scapula is notched at its lateral end which is called as 'suprascapular notch'. In fresh state the superior transverse scapular ligament (STSL) bridges the suprascapular notch, converting it into a foramen the 'suprascapular foramen' which gives passage to the suprascapular nerve through the foramen and the suprascapular vessels pass above the STSL[1]. The suprascapular nerve supplies supra and infraspinatus muscles. Quite often the STSL may undergo ossification resulting in a bony foramen which may vary in size [1]. The bony suprascapular foramen can be very narrow at times. A narrow suprascapular foramen may lead to compression of the suprascapular nerve resulting in a clinical condition called the 'suprascapular nerve entrapment syndrome' charecterised by weakness of the upper arm, difficulty in abduction and external rotation of the shoulder joint and then atrophy of the supraspinatus and infraspinatus muscles. This clinical condition is quite common in sports persons who play volleyball, tennis and badminton where extreme abduction and external rotation of shoulder joint is required. The size of suprascapular notch is an important factor to cause suprascapular nerve entrapment syndrome because narrow suprascapular notch was encountered in those patients with this syndrome Thus,morphological variation of the suprascapular notch is predisposing factors for suprascapular nerve entrapment syndrome [1,2,3,4,5,6,7]. The present study was undertaken to find out the frequency of occurrence of complete ossification of STSL in a collection of south Indian scapulae.

II. Material and Methods:

The study was carried out on 208 adult dry scapulae (94 of right side and 114 of left side) of unknown sex accessed from collections of scapulae available in a number of medical colleges of Tamil Nadu. Only those scapulae which were not damaged near the upper border were used for the study. The upper border of the scapula was examined for the presence of ossification of the suprascapular ligament. Wherever the suprascapular ligament was ossified converting the suprascapular notch into a foramen following measurements were taken with a digital vernier calliper to the nearest mm:

- (1) The middle vertical diameter of the suprascapular foramen-the maximum value of the longitudinal measurements taken in the vertical plane from a point half way along the length of the bony bridge and the deepest point of the suprascapular notch (Figure 1(a));
- (2) The middle transverse diameter of the suprascapular foramen-the maximal distance between the proximal and distal margins of the SSN, taken in the horizontal plane in half dimension of MVD, perpendicular to it (figure 1(a)).
- 3) Width of the bony bar spanning the foramen in the middle.

4)Thickness of the bony bar spanning the foramen

III. Observations:

Complete ossification of STSL was observed in eight scapulae(03.85%-two of right and six of left side).

The mean middle vertical diameter of the suprascapular foramen was $8.785\pm3.41(Rt-9.16\pm4.73;Lt-8.41\pm2.084)$; the mean middle transverse diameter of the suprascapular foramen was $7.48\pm2.55(Rt-8.82\pm3.083;Lt-6.14\pm2.008)$

Width of the bony bar- 4.96 ± 1.732 (Rt- 5.7 ± 1.58 ; Lt- 4.22 ± 0.304)

Thickness of the bony bar-3.945 \pm 1.285 (Rt-3.42 \pm 0.82;Lt-4.47 \pm 1.75)

IV. Discussion:

Bony bridging of the suprascapular notch is a common feature in some animals when compared to human beings. Gray [5] examined 1151 scapulae from various sources, which included 87 Indian scapulae, but he did not find even a single instance of of suprascapular ligament ossification among the Indian scapulae. Keshav Kumar[8] in his study found STSL ossification only in one out of 200 Indian scapulae(0.5%). The resulting suprascapular foramen was of very large size (13mmx7mm). Familial occurrence of ossification of STSL has also been reported: Cohen et.al., [9] have described a case of calcification of suprascapular ligament in a 58 years old man and his son resulting in entrapment neuropathy of the suprascapular nerve, associated with pain, weakness, atrophy of supraspinatus muscle. Osuagwu, et. al., [10] have also reported a case of complete ossification of the supracapular ligament in a Nigerian male adult.

Instances of suprascapular ligament ossification resulting in bifid [11] and trifid [12] apertures have also been reported.

One can see from tables 1[3,5,13-26] and 2[27-39] that the occurrence of ossification of STSL shows wide variation.Brazilian study quotes highest occurrence of ossification of STSL(30.76%),followed by Egyptians(13.6%).

Indian studies show a range of 1.5-10.57% of occurrence of STSL ossification. A study of 76 scapulae from Jarkahand[38] has reported 0.0% of occurrence. Among Indians highest occurrence of ossification of STSL(10.57%) has been from reported from Maharashtra [27] followed by Pondicherry(10.0%)[30]. But another study from Maharashtra [39] using 31cadavers has reported only 1.61% of occurrence of STSL ossification (see table-2). This indicates there can be interestinic variation with an geographical area.

There are many causes of suprascapular nerve dysfunction. These include trauma like scapular fractures, clavicular fractures, shoulder dislocations. Reduction in the space due to crowding in the suprascapular foramen may lead to suprascapular nerve entrapment syndrome (SNES). Around 1% to 2% of the total shoulder girdle pain are considered to be due to SNES [40]. André Thomas [6] was the first to describe the mechanisms leading to the development of suprascapular nerve entrapment syndrome. In his report, Thomas described a case of a young patient who came with a complaint of weakness in the left shoulder during certain activities. Occurrence of suprascapular entrapment neuropathy is well known among athletes, especially volleyball players. Ravindran [41] has reported a case of a brother and sister who were volleyball players for over six years. They presented with right shoulder pain and wasting of the scapular muscles, particularly the infraspinatus. on examination involvement of the rhomboid muscles also, was noticed a suggesting involvement of other nerves in the region such as the dorsal scapular nerve.

A method of classifying the suprascapular notch, using measurements was introduced by Natsis et al. [42]. In his study, five types were proposed, of which complete foramen of the suprascapular notch is the fourth type. Polguj et al. [43] have improved this classification by a new quantitative method based on geometrical parameters, which includes five types.

The anatomical and morphological variations of the bones forming the shoulder joint are of clinical importance. The data presented here will be useful for interpretation of the radiological images, of patients presenting with pain and weakness of shoulder joint. The data may be used for comparison with other studies of Indian scapulae and with those studies of different population groups. The Orthopaedic surgeon may find it useful during surgery of shoulder joint for suprascapular nerve entrapment to avoid accidental injuries to suprascapular nerve.

TABLE 1: FREQUENCY OF OSSIFICATIONS OF THE SUPERIOR TRANSVERSE SCAPULAR LIGAMENT IN DIFFERENT POPULATION GROUPS AROUND THE WORLD.

| Author /Year | Population | Number of | Percentage of scapulae | |
|------------------|---------------|------------------|------------------------|--|
| | group studied | scapulae studied | with ossified STSL | |
| Kajava [13] 1924 | Finland | 133 | 1.5 | |
| Vallois [14, 15] | Italy | 200; 152 | 6.5;6.1 | |
| 1925, 1926 | | | | |

| Gray [5] 1942 | USA | 1151 | 6.34 |
|--------------------------------|-------------|------|-------|
| Hrdicka [16] 1942 | Egypt | 511 | 13.6 |
| Olivier [17]1960 | France | 100 | 5.0 |
| Rengachary et al. [3] 1979 | USA | 211 | 4.0 |
| Edelson [18] 1995 | USA | 1000 | 3.7 |
| Ticker et al. [12] 1998 | USA | 79 | 5.0 |
| Bayramoglu et al. [19] 2003 | Turkey | 32 | 12.5 |
| Tubbs et al. [20] 2003 | USA | 120 | 3.7 |
| Dunkelgrun et al. [21] 2003 | USA | 623 | 5.0 |
| Urg¨uden et al. [22] 2004 | Turkey | 100 | 6.0 |
| Silva et al. [23] 2007 | Brazil | 221 | 30.76 |
| Sinkeet et al. [24] 2010 | Kenya | 138 | 3.0 |
| Wang et al. [25] 2011 | China | 295 | 4.08 |
| Polguj et al. [26] 2013. | Poland | 616 | 4.72 |
| Present study | South India | 208 | 03.85 |

TABLE 2: FREQUENCY OF OSSIFICATIONS OF THE SUPERIOR TRANSVERSE SCAPULAR LIGAMENT AMONG DIFFERENT POPULATION GROUPS IN INDIA.

| Author /Year | Population group | Number of scapulae | Percentage of scapulae with ossified STSL |
|--|------------------|--------------------|---|
| 7 // 1/201202 | | studied | |
| Jadhav et al/2012[27] | Maharashtra | 350 | 10.57 |
| Soni, Malik, Shukla, Chabbra, Gaur/2012[28] | Haryana | 100 | 3.0 |
| Thounaojam, Karam, Singh/2013[29] | North-Eastern | 100 | 2.0 |
| Kannan , Kannan , Anbalagan , Sudha Rao/2014[30] | Pondicherry | 400 | 10.0 |
| Jangde , Singh Arya , Paikra , Basan 4/2015[31] | Central Indian | 73 | 4.1 |
| Basha, Sugavasi/2015[32] | Andhra | 200 | 1.5 |
| Pawar , Manoranjitham/2016[33] | Maharashtra | 105 | 2.85 |
| Manmeet Kour, Sangeeta Gupta/2016[34] | Jammu | 60 | 3.33 |
| Vedha, Vidulatha/2017[35] | Tamilnadu | 250 | 9.2 |
| Desai, Rathwa, Chavda/2018[36] | Gujarat | 200 | 3.5 |
| Bhandari, Acharya, Parveen, Sah/2018[37] | Himachal Pradesh | 200 | 5.7 |
| Rita Kumari, Renu Prasad /2019[38] | Jarkhand | 76 | 0.0 |
| Dandekar,and Dandekar/2019[39] | Maharashtra | 62 | 1.61 |
| | | (31cadavers) | |
| Present study | South India | 208 | 03.85 |

Legends for the figures:

Figures showing measurement of suprascapular foramen.

Fig-1a:

a-vertical diameter of the suprascapular foramen

b-transverse diameter of the suprascapular foramen

c-width of the bony bar bridging the suprascpular foramen

Fig-1b:

d-length of the bony bar bridging the suprascpular foramen

Abbreviations used:

Acr.Pro:acromion process;Cor.pro:coracoid process;Sup.sca.for:suprascapular foramen

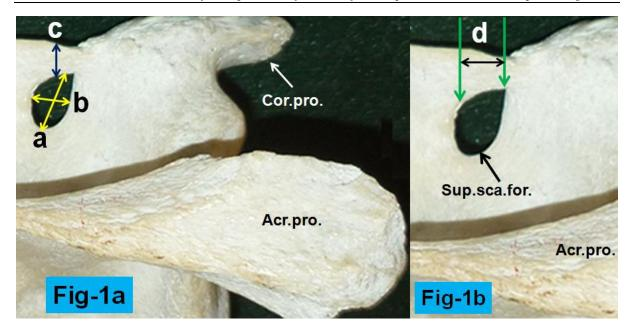

V. **Conclusions:**

During interpretation of the radiological images, of patients presenting with pain and weakness of shoulder joint the morphological variations of the bones forming the shoulder joint are of clinical importance. The data presented here will be useful for comparison with other studies of Indian scapulae and with those studies of different population groups. The Orthopaedic surgeon should be aware of the occurrence of ossification of STSL during surgery of shoulder joint for suprascapular nerve entrapment to avoid accidental injuries to suprascapular nerve.

References:

- Standring S, Ellis H, Healy J, Johnson D, Williams A.: Pectoral girdle, shoulder region and axilla. In: Standring S (ed.). Gray's [1]. Anatomy - The Anatomical Basis of Clinical Practice. New York: Elsevier Churchill Livingstone, 2005; p. 821-822.
- [2]. Rengachary SS, Neff JP, Singer PA, Brackett CF. Suprascapular nerve entrapment neuropathy: A clinical, anatomical and comparative study. Part 1: Clinical study. Neurosurgery 1979; 5:441-445.
- Rengachary SS, Burr D, and Lucas S. "Suprascapular entrapment neuropathy: a clinical, anatomical, and comparative study.II: anatomical study," Neurosurgery. 1979;5 (4):447–451,. [3].
- [4]. Rengachary SS, Burr D, Lucas S, Brackett CE. Suprascapular entrapment neuropathy: a clinical, anatomical, and comparative study. Part 3: comparative study. Neurosurgery 1979; 5:452-455.
- [5]. Gray DJ. "Variations in the human scapulae," American Journal of Physical Anthropology. 1942; 29(1): 57-72.
- [6]. Thomas, A. La paralysie du muscle sous-épineux. Presse.Med. 1936; 64: 1283-1284.
- Thompson WA, Kopell HP. Peripheral entrapment neuropathies of the upper extremity. N Engl J Med, 1959;260: 1261-1265. [7].
- [8]. Keshaw Kumar. Large Suprascapular Foramen with complete ossification of thick suprascapular ligament. The Indian Journal of Bioresearch .2013; 85(1): 45-50.
- [9]. Cohen SB, Dines DM and Moorman III CT. "Familial calcification of the superior transverse scapular ligament causing neuropathy," Clinical Orthopaedics and Related Research. 1997;no.334:131-135.
- [10]. Osuagwu FC, Imosemi IO, Oladejo OW. Sources of cadaver used for dissection at the Ibadan Medical School, Nigeria - Analysis of a three year data. African J Biomed Res. 2004; 7:93-95.
- [11]. Alon M, Weiss S, Fishel B, and Dekel S. "Bilateral suprascapular nerve entrapment syndrome due to an anomalous transverse scapular ligament," Clinical Orthopaedics and Related Research. 1988;no. 234:31-33.
- Ticker JB, Djurasovic M, Strauch RJ. et al., "The incidence of ganglion cysts and other variations in anatomy along the course of [12]. the suprascapular nerve," Journal of Shoulder and Elbow Surgery. 1998; 7(5): 472-478.
- [13]. Kajava, Y. Über den Schultergiirtel der Finen. Ann. Acad. Sci. Fenn, Series A., 1924;21 (5): 1-69.
- Vallois, H.V. Los acromial dans les ragces humaine. L' 1925 Anthropologic, Paris.1925; 35: 977-1022. [14]
- [15]. Vallois, H.V. Variations de la cavite glenoide de L' omoplate. Soc. Biol. Comptes Rendus Hebdomadaires. Soc. Séances et inenoriores. 1926; 94: 559-560.
- Hrdlicka A, "The adult scapula: visual observations," American Journal of Physical Anthropology. 1942;29 (1):73-94.
- [17].
- Olivier G.Pratique Anthropologique. Le Scapulum, Vigot Freres, Paris, France, 1960. Edelson JG, "Bony bridges and other variations of the suprascapular notch," Journal of Bone and Joint Surgery B. 1995;77(3):505– [18].
- [19]. Bayramoglu A, Demiry urek D, Tuccar E, et al., "Variations in anatomy at the suprascapular notch possibly causing suprascapular nerve entrapment: an anatomical study," Knee Surgery, Sports Traumatology, Arthroscopy. 2003;11(6):393-398.
- [20]. Tubbs RS, Smyth MD, Salter G, and Oakes WJ. "Anomalous traversement of the suprascapular artery through the suprascapular notch: a possible mechanism for undiagnosed shoulder pain?" Medical Science Monitor. 2003;9 (3):BR116-BR119.
- Dunkelgrun M, Iesaka K, Park SS, Kummer FJ, and Zuckerman JD. "Interobserver reliability and intraobserver reproducibility in [21]. suprascapular notch typing," Bulletin of the Hospital for Joint Diseases. 2003;61(3-4):118–122.

- [22]. Urg"uden M, Ozdemir H, D"onmez B, Bilbas, ar H, andO guz N. "Is there any effect of suprascapular notch type in iatrogenic suprascapular nerve lesions? An anatomical study," Knee Surgery, Sports Traumatology, Arthroscopy. 2003;12(3): 241–245.
- [23]. Silva JG, Abidu-Figueiredo M, Fernandes RMP. et al., "High incidence of complete ossification of the superior transverse scapular ligament in Brazilians and its clinical implications," International Journal of Morphology. 2007;25(4):855–859.
- [24]. Sinkeet SR, Awori KO, Odula PO, Ogeng'o JA and Mwachaka PM. "Thesuprascapular notch: its morphology and distance from the glenoid cavity in a kenyan population," Folia Morphologica. 2010;69(4): 241–245.
- [25]. Wang H-J, Chen C, Wu L-P, Pan C-Q, Zhang W-J, and Li Y-K. "Variablemorphology of the suprascapular notch: an investigation and quantitative measurements in Chinese population," Clinical Anatomy. 2011;24(1):47–55.
- [26]. Polguj M, Jędrzejewski K, Majos A, and Topol M. "The trifid superior transverse scapular ligament: a case report and review of the literature," Folia Morphologica2012;71(2):118–120.
- [27]. Jadhav, SD, Patil, R J, Roy, PP, Ambali, MP, Doshi, MA & Desai, RR.Suprascapular foramen in Indian dry scapulae. National Journal of Clinical Anatomy. 2012;1(3): 133-135.
- [28]. Soni G, Malik VS, Shukla L, et al. Morphometric Analysis of the Suprascapular Notch. Internet J Biological Anthropology 2012;5(1):1-5
- [29]. Thounaojam K, Karam R, Singh NS. Ossification of transverse scapular ligament. J Evol Med Dent Sci 2013;2(12):1790-91.
- [30]. Kannan U, Kannan NS, Anbalagan J, Rao S. Study of suprascapular notch in Indian dry scapulae with specific reference to the incidence of completely ossified superior transverse scapular ligament. J Clin Diagn Res 2014;8:7-10.
- [31]. Jangde S, Arya RS, Paikra S, Basan K. Bony suprascapular foramen, a potential site for suprascapular nerve entrapment: a morphological study on dried human scapulae. Int J Anat Res.2015;3(3):1316-20.
- [32]. Basha MA, Sugavasi R. Prevalence of ossified superior transverse scapular ligament in south Indian population research article. Int J Health Sci Res. 2015;5(8):534-6.
- [33]. Pawar RM, Manoranjitham R. Study of Anatomical Variations in Adult Human Scapulae Indian Journal of Basic and Applied Medical Research. 2016;59(3): 394-400.
- [34]. Kour M, Gupta S. Morphology of Suprascapular Notch of Scapula and its Clinical Implications . JK Science. 2016;18 (1): 31-34.
- [35]. Vedha S, Vidulatha K. A Morphological Study of Suprascapular Notch and Incidence of Ossification of Superior Transverse Scapular Ligament in South Indian Dry Scapula. Int.J Cur Res Rev. 2017; 9(13):45-49.
- [36]. Desai U, Rathwa A, Chavda S. Morphological classification of suprascapular notch in dry scapulae from population of gujarat: a database for shoulder arthroscopy. Int J Anat Res 2018;6(2.2):5191-5196.
- [37]. Bhandari K, Acharya S, Parveen S, Sah SP Anatomy of Suprascapular Notch and its Association with Suprascapular Nerve Entrapment Syndrome Sch. Int. J. Anat. Physiol. 2018;1(2): 46-50.
- [38]. Kumari R, Prasad R. Morphological study of suprascapular notch of scapula in north indian population, International Journal Of Scientific Research. 2019;8(5):13-14.
- [39]. Dandekar U, Dandekar K. Cadaveric morphological study of superior transverse scapular ligament and its clinical correlation. Indian J Clin Anat Physiol. 2019;6(2):173-8.
- [40]. Zehetgruber H, Noske H, Lang T, and Wurnig C. "Suprascapular nerve entrapment. A meta-analysis," International Orthopaedics, 2002; 26, (6): 339–343.
- [41]. Ravindran M.Two cases of suprascapular neuropathy in a family.Br J Sports Med 2003;37:539–541
- [42]. Natsis K, Totlis T, Tsikaras P, Appell HJ, Skandalakis P, and Koebke J. "Proposal for classification of the suprascapular notch:a study on 423 dried scapulas," Clinical Anatomy. 2007;20 (2):135–139.
- [43]. Polguj M, Jędrzejewski K, Podg'orski M, Majos A, and Topol M. "A proposal for classification of the superior transverse scapular ligament: variable morphology and its potential influence on suprascapular nerve entrapment," Journal of Shoulder and Elbow Surgery. 2013;22(9):1265–1273.

DOI: 10.9790/0853-1901174448 www.iosrjournals.org **48** | Page