# Congenital Cystic Adenomatoid Malformation of Lung: A Case **Report**

Pawan Kumar<sup>1</sup>, Sunilbala K<sup>2</sup>, Imlisenba Lemtor<sup>3</sup>, ThangjaMekhamMaring<sup>4</sup>, Sengseng R sangma<sup>5</sup>, Kambiakdik T<sup>6</sup>

1,3,4,5 (Post Gaduate Trainee, Department of Pediatrics, Regional Institute of Medical Sciences, Imphal, Manipur, India)

2 (Associate professor, Department of Pediatrics, Regional Institute of Medical Sciences, Imphal, Manipur, India) 6 (SeniorResident, Department of Pediatrics, Regional Institute of Medical Sciences, Imphal, Manipur, India) Corresponding Author: Pawan Kumar

Abstract: Congenital cystic adenomatoid malformation is a developmental, non-hereditary, hamartomatous abnormality of lung with unknown etiology. It is rare disease with an incidence of 1 in 25000 to 1 in 35000. It is disease of infancy with most of the cases diagnosed within the first two years of life. We report a case of type 1 CCAM in a 2year old male with brief review of literature.

Key Words: Congenital cystic adenomatoidmalformation, lung.

Date of Submission: 01-01-2020

Date of Acceptance: 16-01-2020

#### I. Introduction

Congenital cystic adenomatoid malformations of lung are rare congenital cystic lung lesions that arise from excessive proliferation of tubular bronchial structures. It is a rare lesion with incidence of 1 in 25000 to 1 in 35000 pregnancies and represents 25% of congenital lung malformations and 95% of congenital lung lesions.<sup>2</sup> It was classified into 3 subtypes in 19773. It was classified again by Stocker in 2002 into 5 types and renamed as congenital pulmonary airway malformation.

### II. **Case Report**

A two years old boy complained of cough and fever on and off since 15 days for which the patient was admitted in our paediatric ward. Patient had multiple similar episodes in the past. Mother attended regular ANC checkup and antenatal USG was taken at 35 weeks of gestation which showed multiple cystic areas in right upper lobe of lung and large one measured 2.41cm (Fig 1). Patient was delivered by normal vaginal delivery and there was no any history of birth asphyxia, icterus, cyanosis and feeding difficulties. Patient had history of mild respiratory distress soon after birth. On examination, there was no pallor, no cyanosis and no clubbing seen, chest expansion was reduced on right side and on percussion hyper resonant sound was heard over right side. On auscultation, air entry was decreased on right side.

On further investigation, chest X- ray (PA view) showed multiple cystic lucencies in right lung field (Fig. 2). CT thorax revealed, multilocular, thin walled, variable sized (ranging from 3mm to 22mm) cystic lesions, surrounded by normal lung parenchyma (Fig 3, 4). All findings were suggestive of type 1 Congenital Cystic Adenomatoid Malformation (CCAM). Patient was treated conservative and referred to paediatric surgery and right upper lobectomy was done.

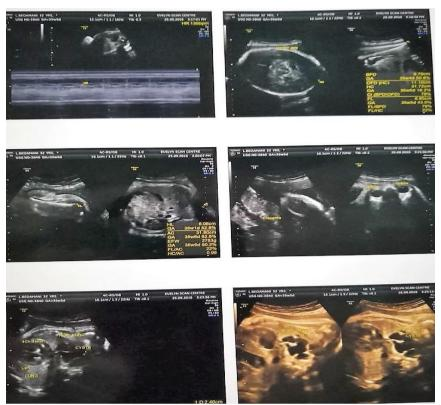

**Figure 1:** Antenatal USG taken at 35 weeks of Gestation.

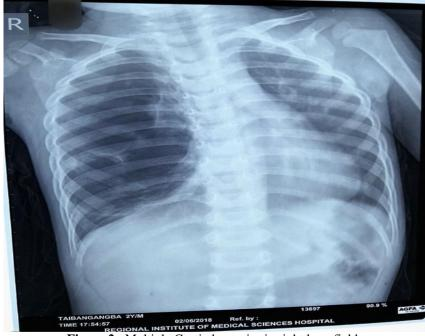

Figure 2: Multiple Cystic lucencies in right lung field

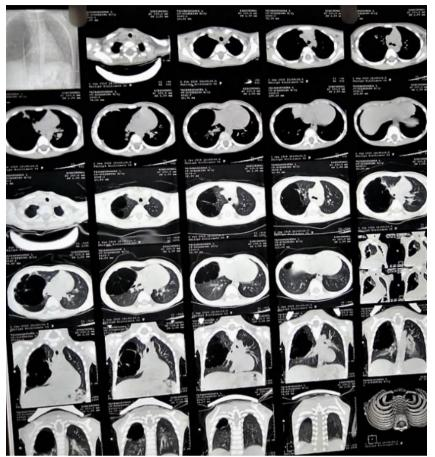

Figure3: CT thorax showing multilocular cyst

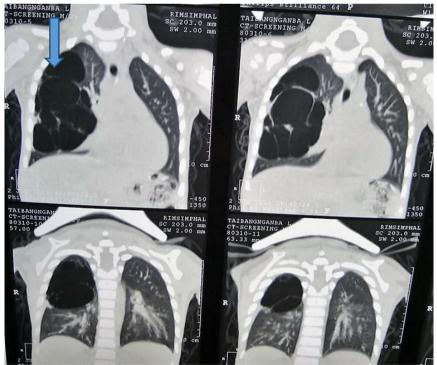

Figure 4: Multilocular cyst of different sizes

## III. Discussion

CCAM is an unusual condition characterised by immature, malformed lung tissues with cystic appearance, which results from an abnormality of branching morphogenesis of the lungs. An adenomatous overgrowth of terminal bronchioles and alveoli leads ultimately to large masses, which communicate with the tracheobronchial tree and have feeding vascularisation from the pulmonary circulation.<sup>6</sup>

Stocker et al 3 subdivided CCAM into three subtypes. Type 1 lesion constitutes 50-70% and is composed of single or large multiple cysts (>2cm) lined by flattened, cuboidal cells frequently producing mediastinal herniation. The walls of cysts contain prominent smooth muscle and elastic tissue. Mucus producing cells seen occasionally but presence of cartilage is extremely rare. Mucin production is unique to type 1 lesion. Type 2 lesions constitute 15-30% and are composed of multiple small cysts (<2cm), lined by ciliated cuboidal to columnar epithelium. Mucus cells and cartilage are not seen. This type is usually associated with systemic anomalies. Type 3 lesions constitute 5-10% and are usually large, bulky, non-cystic lesion producing mediastinal shift. Bronchial like structures are lined by ciliated cuboidal epithelium and separated by masses of alveolus sized structure lined by non-ciliated cuboidal epithelium. Systemic anomalies reported in type 2 are renal anomalies, abdominal wall defects, central nervous system defects, spinal deformities, gastrointestinal defects, cardiac anomalies, sirenomelia and anomalies of reproductive tract.

In 2002, Stocker et al<sup>9</sup> modified this classification by adding two more types (type 0 and 4) and renamed the lesion as CPAM, type 0 of tracheobronchial origin has solid appearance with small and firm lungs and microscopically shows bronchiolar type airway with cartilage, smooth muscle and glands separated by abundant mesenchymal tissue. Type 4 of distal acinar origin has peripheral cystic type, large cysts (>10 cm) lined by flattened epithelium and resting on loose mesenchymal tissue. The new classification is not much used as type 0 lesions are very difficult to differentiate from bronchogenic cyst and the similarities between type 4 and pleura pulmonary blastoma may cause problem in diagnosis. 11

CCAM is rare and usually presents before the age of 3 years. The exact incidence is not known. It is more common in boys than girls and it is usually unilateral. Patients can present with life threatening respiratory distress or a history of recurrent chest infections. Some cases are asymptomatic and are discovered as an incidental finding on radiography. Congenital lobar emphysema can present in a similar way and should be considered in a differential diagnosis. CCAM is best diagnosed with computed tomography. 12

Classification based on prenatal ultrasound findings:

Microcystic lesions (<5mm): usually associated with fetalhydrops and has poor prognosis.

Macrocystic lesions (>5mm): not usually associated with hydrops and has favourable prognosis. 13

The differential diagnosis includes lobar sequestration, bronchogenic cyst, congenital lobar emphysema, or congenital diaphragmatic hernia. Antenatally, it can lead to fetal hydrops and maternal polyhydramnios compromise. In adult patient, CCAM is a nidus for pneumonia, intralobar sequestration and development of bronchogenic carcinoma1. 14,15,16

Serial antenatal sonographic evaluation, good obstetric care and delivery at a tertiary centre are preferred plan of treatment for antenatally detected cases. Postnatal and in adults patients, lobectomy is the treatment of choice for symptomatic cases. <sup>2,5,14,15</sup>

Prognosis also depends on Stocker type, type 1 lesions carry overall good prognosis. In type 2 lesion, it is the associated anomalies that determine the prognosis. Type 3 lesions carry bad prognosis as they are usually large and present with cardiovascular compromise. Overall bilateral involvement, associated with hydrops and congenital anomalies carry poor prognosis.<sup>8</sup>

## References

- [1]. Sood M, Sharma S. Congenital cystic adenomatoid malformation of lung A case report. CurrtPediatr Res. 2011;15:61-3.
- [2]. Sahu S, Muthuvel S, Naware SS, Dhavala SS. Congenital cystic adenomatoid malformation of lung . Med J Armed Forces India. 2008;64:268-9.
- [3]. Stocker JT, Madewell JE, Drake MM. Congenital cystic adenomatoid mal-formation of the lung. Classification and morphologic spectrum. Hum Pathol. 1977; 8:155-71.
- [4]. Stocker JT. Congenital pulmonary airway malformation: A new name and an expanded classification of congenital cystic adenamotoid malformation of the lung. Histopathol. 2002;41:424-31.
- [5]. Feng A, Cai H, Sun Q, Zhang Y, Chen L, Meng F. Congenital cystic adeno-matoid malformation of lung in adults: 2 rare cases report and review of the lit-eratureDiagnPathol. 2012;7:37.
- [6]. O. C. Loachimescu and A. C. Mehta. From cystic pulmonary airway mal-formation to brochioloalveolar carcinoma and adenocarcinoma of the lung. EurRespir J 2005; 26: 1181-1187.
- [7]. Sfakianaki AK, Copel JA. Congenital cystic lesions of the lung: Congenital cystic adenomatoid malformation and brochopulmonary sequestration. Rev Obstet Gynecol. 2012; 5:85-93.
- [8]. Annam V, Korishetty SI, Yelikar BR, Hippargi SB, Shivalingappa DB. Bilat-eral congenital cystic adenomatoid malformation, Stocker type 3 with associat-ed findings and review of literature. Indian J PatholMicrobiol. 2010;53:331-3.
- [9]. Stocker JT. Congenital pulmonary airway malformation: A new name and an expanded classification of congenital cystic adenomatoid malformation of the lung. Histopathol. 2002; 41: 424-31.
- [10]. Anand M, Deshmukh SD, Naik A, Gaopande V. Congenital cystic adeno-matoid malformation in an adolescent: An unusual presentation with pleural effusion and pneumatocele. Indain J Chest Dis Allied Sci. 2011; 53;173-6.

- [11]. Feng A, Cai H, Sun Q, Zhang Y, Chen L, Meng F. Congenital cystic ade-nomatoid malformation of lung in adults; 2 rare cases report and review of the literature.
- [12].
- D Boon, T Llewellyn and P Rushton, A strange case of a tension pneu-mothorax. Emerg Med J 2002;19:470-471.

  Adzick NS, Harrison MR, Glick PL, Golbus MS, Anderson RL, Mahony BS et al. Fetal cystic adenomatoid malformation: prenatal [13]. diagnosis and natural history. J PediatrSurg 1985 Oct; 20(5): 483-488.
- [14]. Zeidan S, Hery G, Lacroix F, Gorincour G, Potier A, Dubus JC et al. In-tralobar sequestration associated with cystic adenomatoid malformation: Diag-nostic and thoracoscopic pitfalls. SurgEndosc. 2009;23:1750-3. (PubMed)
- [15]. Belcher E, Lawson MH, Nicholson AG, Davison A, Goldstraw P. Congen-ital cystic adenomatoid presenting as in flight systemic air embolisation. EurRespir J. 2007;30:801-4. (PubMed)
- [16]. Loachimescu OC, Mehta AC. From cystic pulmonary airway malformation to bronchioloalveolar carcinoma and adenocarcinoma of the lung. EurRespir J. 2005;26:1181-7.

Pawan Kumar,et.al. "Congenital Cystic Adenomatoid Malformation of Lung: A Case Report" IOSR Journal of Dental and Medical Sciences (IOSR-JDMS), 19(1), 2020, pp. 08-12.