Assesment Of Anatomical Position And Variations In Mental Foramen For Implant Dentistry

DR .R. YASODAI*1, DARSANAA.Y *1, VAIBAVA KEERTHANA.S*2 ,NAZRIN.N 2**, NAYANTHARA.A.V2**

Reader, Anatomy, RVS dental college and hospital, Coimbatore

1*,2**BDS-First year-student, RVS dental college and hospital, Coimbatore

*2 Senior lecturer, Orthodontics, RVS dental college and hospital, Coimbatore

Abstract:

Understanding the anatomical characteristics of mental foramen is crucial in surgical dentistry, particularly during osteotomy procedures to prevent neurological complications during implant surgery. This study aims to evaluate the position and depth of the mental foramen for optimal implant placement.

Keyword: implant, mental foramen, accessory foramen, eruption, non-eruption tooth

Date of Submission: 22-07-2024 Date of Acceptance: 02-08-2024

I. Inroduction:

The mental foramen is situated on the anterolateral aspect of the body of the mandible. It represents an exit to blood vessels and nerves[1,2]. This foramen encompasses mental nerve which is a branch of inferior alveolar nerve which is branch of trigeminal division. It supplies lips and lower jaw[3,4]. It is important to know the location of mental foramen for implant dentistry as the location of mental foramen varies from person to person. During the implant placement, [5] if mental nerve damage occurs the patient may feel numbness ,pain and affects the doctor patient relationship. To overcome these errors in dentistry,[6]

the dental surgeons must know the anatomical position and variations during minor surgeries. Variation in mental foramen is influenced by age, sex, race or abnormalities in jaw. They may be round, oval, irregular or may be absent.

II. Aim:

To identify the variation of mental foramen in human adult skull for implant placement.

III. Materials And Methods:

This work is carried out in the department of anatomy, RVS dental college, Sulur. The samples are taken from the dry human skulls. About 20 adult mandibles and 15 old aged mandibles were measured.

Visual examinations are done to find parameters like location, size, position, shape and the distance from alveolar ridge to anterior border of mental foramen are observed for statistical analysis. Statistical analysis were tabulated to find variations.

The obtained values are entered in Microsoft Excel sheet.

IV. Result:

The table below enumerates the average distance of mental foramen from its anterior border to the alveolar crest ridge.

The maximum distance observed is about 1.4cm below the premolars.

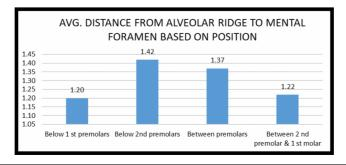

The average location of mental foramen is found to be below 2nd premolars.

The location of mental foramen varies from person to person. They may be classified as;

CLASS 1: Below 1st premolar;

CLASS 2: Below 2nd premolars;

CLASS 3: Between premolars;

CLASS 4: Between 2nd premolar and 1st molar;

CLASS 5: Below canine.

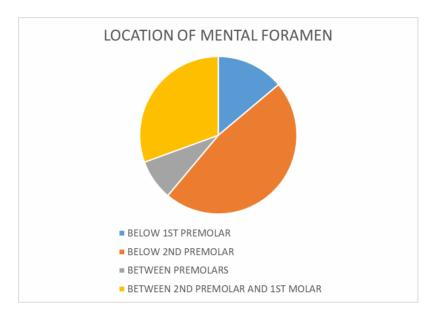

The size of mental foramen in the dry human skull are round and bilaterally present at both the sides of the mandible.90 percent of skull have round foramen and remaining few skull have oval and other variations are seen.





V. Discussion:

Out of 35 dry skulls; 2 accessory and bilobed mental foramen were seen[9]. Thus it can reduce the incidence of misjudgments during implant placement and maxillofacial surgery. [10]



The distance between the mental foramen and accessory mental foramen is 2.1mm

Any foramen in addition to mental foramen is known as accessory mental foramen in the body of mandible.

To overcome these errors in dentistry, CBCT [cone beam computed tomography] scans are recommended by dentists. These CBCT scans are easy to diagnose, exposes less radiations, precise positioning of implants can be done[11,12].

After finding the location through CBCT scan, implants must be located 4mm away from the mental foramen.

DOI: 10.9790/0853-2308010508 www.iosrjournals.org 3 | Page

VI. Conclusion:

Thus knowledge of assessment of anatomical landmark and variations can reduce unsolicited complications and can satisfy the patients with successful treatment with less pain.

Reference:

- [1] Apinhasmit, W.; Methathrathip, D.; Chompoopong, S.; Sangvichien, S. Mental Foramen In Thais: An Anatomical Variation Related To Gender And Side. Surg. Radiol. Anat. 2006, 28, 529–533. [Google Scholar] [Crossref]
- [2] Sheikhi, M.; Kheir, M.K. Cbct Assessment Of Mental Foramen Position Relative To Anatomical Landmarks. Int. J. Dent. 2016, 2016, 5821048. [Google Scholar] [Crossref] [Green Version]
- [3] Goyushov, S.; Tözüm, M.D.; Tözüm, T.F. Assessment Of Morphological And Anatomical Characteristics Of Mental Foramen Using Cone Beam Computed Tomography. Surg. Radiol. Anat. 2018, 40, 1133–1139. [Google Scholar] [Crossref]
- [4] Phillips Jl, Weller Rn, Kulild Jc. The Mental Foramen: Part I. Size, Orientation, And Positional Relationship To The Mandibular Second Premolar J Endod. 1990;16:221–3
- [5] Smajilagić A, Dilberović F. Clinical And Anatomy Study Of The Human Mental Foramen Bosn J Basic Med Sci. 2004:415–23
- [6] Greenstein G, Tarnow D. The Mental Foramen And Nerve: Clinical And Anatomical Factors Related To Dental Implant Placement A Literature Review J Periodontol. 2006;77:1933–43
- [7] Hashiba Y, Ueki K, Marikina K, Nakagawa K, Yamamoto E, Matsubara K. Relationship Between Recovery Period Of Lower Lip Hypoesthesia And Sagittal Split Area Or Plate Screw Position After Sagittal Split Ramus Osteotomy Oral Surg Oral Med Oral Pathol Oral Radiol And Endod. 2008;105:11–5
- [8] Loudon J. Beware The Mental Foramen Br Dent J. 2011;210:293
- [9] Apostolakis D, Brown Je. The Anterior Loop Of The Inferioralveolar Nerve: Prevalence, Measurement Of Its Length And A Recommendation For Interforaminal Implant Installation Based On Cone Beam Ct Imaging. Clin Oral Implant Res. 2012;23:1022–3
- [10] Igarashi C, Kobayashi K, Yamamoto A, Morita Y, Tanaka M. Double Mental Foramina Of The Mandible On Computed Tomography Images: A Case Report. Oral Radiol. 2004;20:68–71.
- [11] Naitoh M, Yoshida K, Nakahara K, Gotoh K, Ariji E. Demonstration Of The Accessory Mental Foramen Using Rotational Panoramic Radiography Compared With Cone-Beam Computed Tomography. Clin Oral Implants Res. 2011;22:1415–1419.
- [12] Kulkarni S, Kumar S, Kamath S, Thakur S. Accidental Identification Of Accessory Mental Nerve And Foramen During Implant Surgery. J Indian Soc Periodontol. 2011;15:70–7