Demineralized Freeze Dried Bone Matrix with PRF and Hydroxyapatite Graft with PRF, as Ridge Preservatives Following Extractions –A Comparative Clinical and Radiological Study

Dr. Nikhila G¹, Dr. Neha Nainoor², Dr. Shobha E S³, Dr. Prashanth N T⁴, Dr. Vinod Rangan⁵, Dr. Rayan Malick⁶, Dr. Shavari Shetty⁷

¹(Department of Oral and Maxillofacial Surgery, Dayananda Sagar College of Dental Sciences, Bangalore) ²(Department of Oral and Maxillofacial Surgery, Dayananda Sagar College of Dental Sciences, Bangalore) ³(Department of Oral and Maxillofacial Surgery, Dayananda Sagar College of Dental Sciences, Bangalore) ⁴(Department of Oral and Maxillofacial Surgery, Dayananda Sagar College of Dental Sciences, Bangalore) ⁵(Department of Oral and Maxillofacial Surgery, Dayananda Sagar College of Dental Sciences, Bangalore) ⁶(Department of Oral and Maxillofacial Surgery, Dayananda Sagar College of Dental Sciences, Bangalore) ⁶(Department of Oral and Maxillofacial Surgery, Dayananda Sagar College of Dental Sciences, Bangalore) ⁷(Department of Oral and Maxillofacial Surgery, Dayananda Sagar College of Dental Sciences, Bangalore) ⁷(Department of Oral and Maxillofacial Surgery, Dayananda Sagar College of Dental Sciences, Bangalore)

ABSTRACT

Background and Objectives: The purpose of this study was to compare the efficacy of Demineralized Freeze-Dried Bone Allograft (DFDBA) with Platelet Rich Fibrin (PRF), and Hydroxyapatite bone graft (HA) with Platelet Rich Fibrin (PRF) as ridge preservatives in extraction sockets of maxillary teeth.

Materials and Methodology: 60 extraction sites were selected and divided into Group A and Group B. Each group comprising of thirty extraction sites were subjected to one of the two modalities of treatment (DFDBA with PRF and HA with PRF) for maxillary extraction socket. Post-operatively the patients were evaluated clinically for pain and wound healing and radiographically for bone height, width and relative bone density using radiographs taken at interval of 1st month, 3rd month and 6th month.

Results: Results did show statistical differences (p>0.05) for parameters like bone height and density with Group A, when compared with Group B. Radiographically Bone height and Bone density was significantly higher in DFDBA with PRF group when compared with HA and PRF group. Clinically there was no difference in terms of soft tissue healing with both the groups.

Interpretation and Conclusion: Our study suggested that even though both modalities used in this study were effective for grafting extraction sockets, DFDBA and PRF group proved to be better in terms of bone height and density postoperatively. We concluded that the overall summation of the results of the study showed that DFDBA with PRF seems to offer better significant results both clinically and radiographically than HA and PRF in ridge preservation of maxillary extraction sockets.

Keywords: Demineralized Freeze Dried Bone Allograft; Hydroxyapatite bone graft; Platelet Rich Fibrin; Maxillary Extraction Socket.

Date of Submission: 25-01-2023	Date of Acceptance: 08-02-2023

I. INTRODUCTION

Tooth extraction often results in decrease in volume and morphological change of the alveolar socket. These changes can make replacement of teeth difficult. Tooth extraction normally results in significant resorption of the alveolar ridge. The bone resorption process is initiated immediately after extraction, leading to an average of 40–60% decrease in the horizontal and vertical dimensions of the alveolar ridge, especially during the first 2 years ¹. The majority of post extraction bone loss is more evident on the buccal aspect of the ridge andoccurs predominantly within the first 3months².

Post extraction maintenance of the alveolar ridge minimizes residual ridge resorption (RRR) and, thus, allows replacement of teeth that satisfy esthetic and functional criteria. In order to preserve the original ridge dimensions following extraction, various bone grafts and substitutes have been suggested and utilized for grafting of the post extraction socket, such as autogenous bone, demineralized freeze-dried bone allograft, mineralized freeze-dried bone allograft, deproteinized bovine bone, alloplastic polymers and bioactive glasses alone or in combination with absorbable or non-absorbable membrane are widely tested.

Bone loss in grafted sockets is seen to be less than 2mm and 0.5mm in width and height respectively as

compared to non-grafted sockets where the resorption was ranging uptoabout2-6mm and 1mm in width and height respectively^{2,3}.

Demineralized freeze-dried bone graft (DFDBA) is an allograft. It is an osteoconductive and osteoinductive product, but has no osteogenic capacity because of its processing. Decalcification process of DFDBA, exposes on its surface, the bone morphogenic proteins (BMPs) which are osteo-inductive⁴, that is, they induce differentiation of mesenchymal cells into cartilage and bone. In addition, the freeze-drying process at

-196°C destroys the antigenicity of the DFDBA⁵. The osteoinductive capacity of DFDBA can be affected by storage, demineralization process, washing procedure, sterilization method and vary from donor to donor resulting in differences between and within products. DFDBA has no immunological rejection as the antigenic surface structure of the bone is destroyed during freeze-drying at -196°C⁵. Since DFDBA was found to be effective and safe as an option of bone grafting, it has been widely used to induce bone formation in various procedures. When it is used in osseous defects, it bypasses the phase of obligatory resorption and shows early evidence of new boneformation.

Calcium hydroxyapatite (HA) is a biocompatible osteo-conductive material, HA has low-density ultraporous structure, which allows migration of osteoblasts, fibroblasts and osteoclasts, providing a scaffold for bone to grow⁵. Calcium HA can be obtained from natural sources as well as from a synthetic process. Hydroxyapatite is an apatite of calcium phosphate, Ca10(PO4)6 (OH)2, a ceramic naturally found in vertebrate tooth and bone. The compound has a Ca/P mole ratio of 1.67, and is formed by precipitation of calcium nitrate and ammonium dihydrogen phosphate. Each pore is 100-140Um with constant inter-porous distance. Hydroxyapatite alone has been found to be insufficient for formation of bone in numerous studies. Hydroxyapatite has only osteoconductive properties. Mixing it with autologous bone marrow or graft would provide an osteoinductive stimulus.

Platelet rich fibrin (PRF) is a fibrin matrix in which platelet, cytokines, growth factors and cells are trapped and may be released after a certain time and that can serve as a resorbable membrane⁶. Platelet-rich fibrin (PRF) was first introduced in France by Choukroun and colleagues ⁶, and has been most widely used in cardiothoracic surgery, vascular surgery, general surgery, plastic surgery, to reduce postoperative hematoma, and in sinus lift procedures and implantation. PRF is simply centrifuged blood without any addition. PRF consists of a fibrin matrix polymerized in a tetra molecular structure, with incorporation of platelets, leucocytes, cytokines, and circulating stem cells.

Clinical studies reveal that this biomaterial would be a favourable matrix for the development of a coherent healing, without any inflammatory excess. PRF in the form of a platelet gel can be used in conjunction with bone grafts, which has several advantages, such as promoting wound healing, bone growth and maturation, wound sealing and haemostasis, and imparting better handling properties to graft materials. It can also be used as a membrane. Many clinical trials suggest the combination of bone grafts and PRF to enhance bone density.

The aim of this study was to evaluate clinically and radiographically the efficacy of osteo-inductive decalcified freeze-dried bone allograft with PRF and osteo-conductive hydroxyapatite allograft with PRF on bone healing after extraction of maxillary teeth with objectives to clinically evaluate pain and wound healing following extraction and bone grafting and to evaluate the height, width and bone density radio-graphically at 1st month, 3rdmonth and 6th month post-operatively.

II. MATERIALS AND METHODOLOGY

The study included patients reporting to the Department of Oral and Maxillofacial Surgery, Dayananda Sagar College of Dental Sciences and Hospital Bangalore, requiring extraction of maxillary teeth. A clinical and radiographic study was planned after the due approval from Ethical Committee. The study involved both male and female patients.

Inclusion criteria:

- 1. Patients of age 18 years and above.
- 2. Maxillary teeth which otherwise cannot be restored or rehabilitated.Exclusion criteria:
- 1. Patients with Uncontrolled or severe systemic diseases.
- 2. Patients with bleeding disorders or on medication associated with compromised bone healing
- 3. Patients with deleterious habits such as smoking.
- 4. Patients unwilling to be part of the study.

A custom made case history proforma was designed for the study to record the case history. After obtaining the complete history, patients were examined clinically and were explained about the procedure, its complications and the follow up period involved in the study. A Written Informed consent was obtained from all the patients. A total of 60 extraction sites of maxillary teeth indicated for extraction was included in the study. They were randomly divided into Group A and Group B of 30 in each group using coin toss method.

For Group A, which included 30 extraction sites, demineralized freeze-dried bone graft with platelet

rich fibrin was filled into the socket and in Group B, which included 30extraction sites, hydroxyapatite bone graft with platelet rich fibrin was filled into the socket.

Demineralized freeze-dried bone graft – Demineralized freeze-dried bone graft (**Figure 1**) for study was procured from TATA MEMORIAL HOSPITAL, MUMBAI.

Hydroxyapatite bone graft – Hydroxyapatite bone graft (**Figure 2**) for study was procured from SURGIWEAR COMPANY

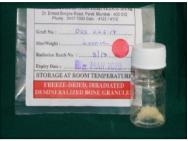



Figure 1: Demineralised Freeze-Dried Bone Allograft

Figure 2: Hydroxyapatite Graft

Preparation of Platelet Rich Fibrin (PRF)

Routine hematological investigation and informed consent were taken before withdrawal of blood for platelet rich fibrin preparation. A tourniquet was placed on the hand from which blood was to be drawn. In all patients, brachial vein in the ante-cubital fossa was used for blood withdrawal. An 18-gauge needle was used for drawing blood. 5ml of blood was drawn from the patient and placed in test tube with no anticoagulant. The tube was then placed in a centrifugal machine and centrifuged at 3,000 revolutions per minute (RPM) for 10 min, after which it settles into the following three layers (**Figure 3**): (a) Upper fraction - straw-colored acellular plasma (b) Middle fraction – containing the fibrin clot. (c) Lower colored fraction – containing red blood cells (RBCs)



Figure 3: PRF Prepared by Centrifugation of Blood Figure 4: PRF Membrane

The upper straw-colored layer is then removed and middle fraction is collected, 2 mm below to the lower dividing line, which is the PRF. The mechanism involved in this is; the fibrinogen concentrated in upper part of the tube,

combines with circulating thrombin due to centrifugation to form fibrin. A fibrin clot is then formed in the middle between the red corpuscles at bottom and acellular plasma at the top. The clot is platelets trapped massively in fibrin meshes. The success of this technique entirely depends on time gap between the blood collection and its transfer to the centrifuge and it should be done in least time. Owing to the absence of an anticoagulant, blood begins to coagulate as soon as it comes in contact with the glass surface. Therefore, for successful preparation of PRF, speedy blood collection and immediate centrifugation, before the clotting cascade is initiated, is absolutely essential. PRF can be made into a membrane by squeezing out the fluids in the fibrin clot (**Figure 4**).

Surgical procedure

The surgical area was anesthetized. Teeth were extracted with minimum trauma to the investing tissues. Forceps and elevators were used with great care to preserve the buccal bone and surrounding soft and

hard tissues. The socket was curetted with soft tissue curettes and irrigated with normal saline to remove any granulation tissue if present.

• In Group A patients – Demineralized Freeze Dried Bone Graft (DFDBG) was condensed into extraction sockets until the crestal level, and platelet rich fibrin(PRF)was used as a barrier to cover the graft material as a membrane. (**Figure 5**)

• In Group B patients –Hydroxyapatite graft (HA) was condensed into extraction socket until crestal level and platelet rich fibrin (PRF) was used as a barrier to cover the graft material as a membrane. (**Figure 6**) In both the groups, the flaps were sutured with horizontal mattress suture technique, to cover as much as possible of the biomaterials. Postoperative instructions were given, and the patients were recalled at the intervals of 7 days, 1stmonth, 3rd month and 6th month and clinical and radiographic measurements were recorded.

Figure 5: Group A- Demineralized Freeze-Dried Bone Allograft with PRF

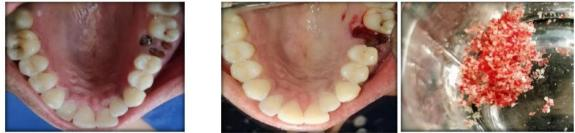

PRE- OP

POST-OP

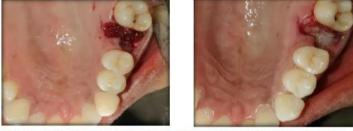

EXTRACTION SOCKET FILLED WITH GRAFT FOLLOWED BY PRF PLACEMENT

Figure 6: Group B – Hydroxyapatite Graft with PRF

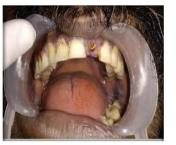

PRE- OP

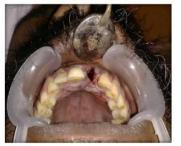

POST- OP

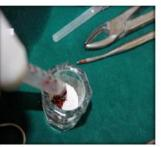

DFDBA GRAFT

HA GRAFT

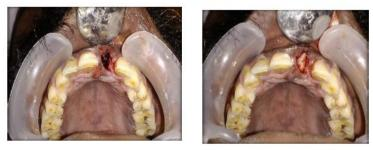

EXTRACTION SOCKET FILLED WITH GRAFT FOLLOWED BY PRF PLACEMENT

Clinical Evaluation

Patients of both the groups were assessed clinically on 7th day for presence of:

• **PAIN** which was evaluated using a 10-point Visual Analog Scale, with a score of "0" equal to "no pain" and "10" equal to "very severe pain", and

• **WOUND HEALING** which was evaluated as uneventful or eventful. In case of eventful healing, it was evaluated based on sloughing i.e. presence/ absence of slough tissue over the socket and wound dehiscence based on the wound gapping or tissue loss from the region of the socket.

Radiographic Evaluation

Radiographic assessment for bone healing was done using radiovisiography (RVG) at 1^{st} month and 3^{rd} month and 6^{th} month post-operatively (**Figure 7 & 8**). Radiographs were taken by the same personnel on every follow- up and were standardized by keeping the exposure parameters constant, using position indication devices (PID). Parameters were assessed were height, width and density of the bone. The extraction sockets were measured using computer graphic software program – Image J.

The radiographic images were transferred to Image J software. Linear measurement tool option available in a software was used to measure height and width of extraction socket. Then tracing of the size of the residual cavity using freehand selections tool was done for each defect. The gray value of the residual cavity which is denoted as 'mean' was calculated. The gray value of the residual cavity was calculated on all RVGs. This indicated the density of defect. The increasing mean value of the surgical defect over time gave us the relative bone filling in the area of the socket.

Height, width and bone regeneration results of the participants in Group A and Group B at 1st month, 3rd month and 6th months were assessed and compared and statistically analyzed.

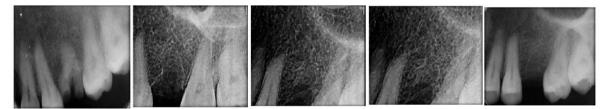

Figure 7: Post- Operative Radiographic Assessment of Group A; Pre-op, 7th day, 1st month, 3rd month, 6th month

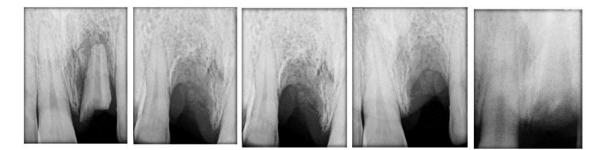

Figure 8: Post- Operative Radiographic Assessment of Group B; Pre-op, 7th day, 1st month, 3rd month, 6th month

• Antibiotics (Cap Amox 500mg t.i.d for five days) and analgesic drugs (Tab Divon plus t.i.d for three days) wereprescribed along with oral hygiene maintenance instructions.

• Patients were checked for any pain/swelling/infection/ wound break down in the grafted region on the seventhday and one month postoperatively.

• Suture removal was done on the seventh day following the procedure.

Statistical Analysis:

The study data was analyzed using SPSS [Statistical Package for Social Sciences] software V .22, IBM.Corp. The frequency distribution was expressed in terms of number & percentage for categorical variables [each study parameter] to be compared between the two groups. Chi Square test was used to compare the distribution / association of the study variables between the two groups at each time interval. The mean & SD

was obtained and was compared between the groups using one-way ANOVA test followed by Tukey's HSD test as the Post hoc analysis. The level of significance [P-Value] was set at P<0.05. III. RESULTS

1. Pain:

TABLE 1: Comparison of post-operative presence of pain between HA and DFBDA group								
Pain		НА	DFDBA					
rain	n	%	n	%				
Absent	27	90%	26	87%				
Present	3	10%	4	13%				
Total	30	100%	30	100%				

In HA group, pain was present in 10% of cases whereas in DFDBA group pain was present in13% of cases

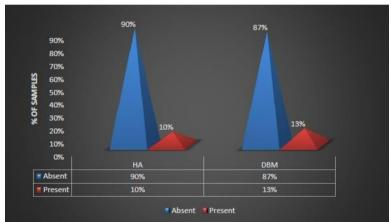

GRAPH 1: Comparison of post-operative presence of pain between HA and DFBDA group

2. Wound Healing:

	I	HA	DFDBA		
Wound Healing	n	%	n	%	
Uneventful	29	97%	28	93%	
Sloughing	1	3%	2	7%	
Total	30	100%	30	100%	

In HA group, wound healing was uneventful in 97% of cases whereas in DFDBA group wound healing was uneventful in 93% of cases.

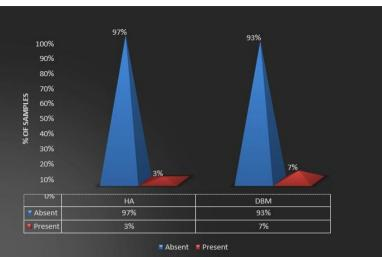

GRAPH 2: Comparison of post-operative wound healing between HA and DFBDA group

3.	Comparison of bone height between the groups using (t-test)
TAR	IF 3: Comparison of the mean have beight between HA & DEDRA group

				StdDev	SE of	Mean		Р-
Height	Group	n	Mean		Mean	Difference	t	Value
7th Day	HA	30	11.75	1.22	0.23			
	DFDBA	30	11.62	1.15	0.21	0.132	0.428	0.671
1st Month	НА	30	11.78	1.32	0.25			
	DFDBA	30	12.46	1.06	0.19	-0.684	-2.200	0.032*
3rd Month	НА	30	11.75	1.31	0.24			
	DFDBA	30	12.42	1.03	0.19	-0.672	-2.196	0.032*
6th Month	НА	30	11.80	1.34	0.26			
	DFDBA	30	12.70	1.05	0.20	-0.904	-2.785	0.007*

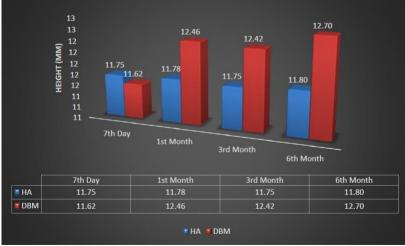

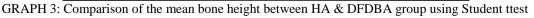

On 7th day, higher mean height was recorded in HA group compared to DFDBA group but the difference between them was not statistically significant (P>0.05). At 1st month, higher mean height was recorded in DFDBA group compared to HA groupand the difference between them was statistically significant (P<0.05). At 3rd month, higher mean height was recorded in DFDBA group compared to HA groupand the difference between them was statistically significant (P<0.05). At 3rd month, higher mean height was recorded in DFDBA group compared to HA groupand the difference between them was statistically significant (P<0.05). At 6th month, higher mean height was recorded in DFDBA group compared to HA groupand the difference between them was statistically significant (P<0.01). TABLE 3 and GRAPH 3 shows Comparison of the mean bone height between HA and DFDBA Group. Result of the present study shows that there was significant statistical difference in bone height in the two groups, as measured postoperatively in 1st, 3rd and 6th month.

TABLE 4:	Comparisor	n of the mean	n bone widt	h between	HA and I	DFDBA groupus	ing Studen	t t test
Width	Group	n	Mean		SE of Mean	Mean Difference	t	P- Value
7th Day	HA	30	5.19	0.72	0.13			
	DFDBA	30	4.81	0.76	0.14	0.376	1.948	0.056
st Month	HA	30	5.28	0.65	0.12			
	DFDBA	30	4.94	0.74	0.14	0.343	1.884	0.065
Brd Month	HA	30	5.33	0.67	0.12			
	DFDBA	30	5.04	0.75	0.14	0.294	1.588	0.118
oth Month	HA	30	5.38	0.61	0.12			
	DFDBA	30	5.11	0.79	0.15	0.267	1.398	0.168

4.	Comparison of bone width between the groups: (t-test)

*denotes significant difference

On 7th day, higher mean width was recorded in HA group compared to DFDBA groupbut the difference between them was not statistically significant (P>0.05). At 1st month, higher mean width was recorded in HA group compared to DFDBA groupbut the difference between them was not statistically significant (P>0.05). At 3rd month, higher mean width was recorded in HA group compared to DFDBA groupbut the difference between them was not statistically significant (P>0.05). At 3rd month, higher mean width was recorded in HA group compared to DFDBA groupbut the difference between them was not statistically significant (P>0.05). At 6th month, higher mean width was recorded in HA group compared to DFDBA groupbut the difference between them was not statistically significant (P>0.05). TABLE 4, GRAPH 4 shows Comparison of the mean bone width betweenHA and DFDBA Group. Result of the present study shows that there was no significant statistical difference in bone width in the two groups, as measured postoperatively in 1st, 3rd and 6th month

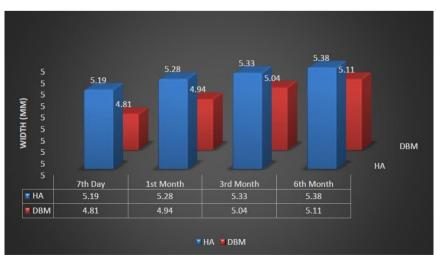

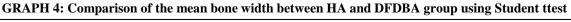

				StdDev	SE of	Mean		Р-
Density	Group	n	Mean		Mean	Difference	t	Value
	HA	30	76.70	21.69	4.03			
7th Day	DFDBA	30	83.94	17.13	3.13	-7.241	-1.426	0.159
	HA	30	93.19	16.98	3.15			
	DFDBA	30	103.52	21.20	3.87	-10.335	-2.062	0.044*
3rd Month	HA	30	108.12	16.28	3.02			
	DFDBA	30	118.67	15.43	2.82	-10.547	-2.554	0.013*
6th Month	HA	30	123.71	17.36	3.34			
	DFDBA	30	132.65	14.68	2.77	-8.945	-2.066	0.043*

5. Comparison of bone density between the groups: (t-test)

*denotes significant difference

On 7th day, higher mean density was recorded in DFDBA group compared to HA group but the difference between them was not statistically significant (P>0.05). At 1st month, higher mean density was recorded in DFDBA group compared to HA group and the difference between them was statistically significant (P<0.05). At 3rd month, higher mean density was recorded in DFDBA group compared to HA group and the difference between them was statistically significant (P<0.05). At 3rd month, higher mean density was recorded in DFDBA group compared to HA group and the difference between them was statistically significant (P<0.05). At 6th month, higher mean density was recorded in DFDBA group compared to HA groupand the difference between them was statistically significant (P<0.05). TABLE 5 and GRAPH 5 shows Comparison of the mean relative bone density between DFDBA and HA Group Student t test. Result of the present study shows that there was significant statistical difference in relative bone density in the two groups, and there was greater increase in relative mean gray value in DFDBA group than HA group, as measured postoperatively in 1st, 3rd and 6th month.

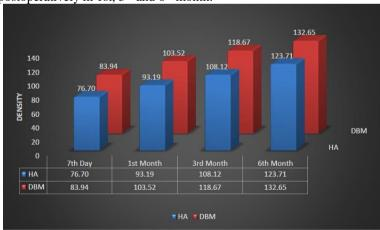

GRAPH 5: Comparison of the mean relative bone density between HA and DFDBA group

Time	n	Mean	Std Dev	SE of	Mean	t	P-Value
Interval				Mean	Difference		
7th Day	29	11.75	1.22	0.23			
1 st Month	29	11.78	1.32	0.25	-0.028	-0.306	0.762
7th Day	29	11.75	1.22	0.23			
3 rd Month	29	11.75	1.31	0.24	0.003	0.036	0.972
7th Day	27	11.73	1.22	0.23			
6 th Month	27	11.80	1.34	0.26	-0.067	-0.638	0.529
1 st Month	29	11.78	1.32	0.25			0.420
3 rd Month	29	11.75	1.31	0.24	0.031	.031 0.787	0.438
1 st Month	27	11.79	1.36	0.26			
6 th Month	27	11.80	1.34	0.26	-0.011	-0.195	0.847
3 rd Month	27	11.77	1.35	0.26			
6 th Month	27	11.80	1.34	0.26	-0.030	-1.217	0.235

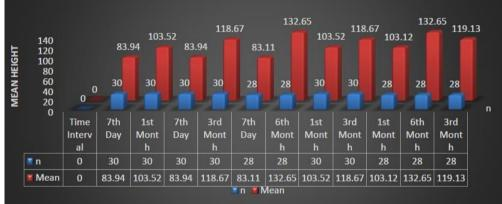

GRAPH 6: Comparison of bone height within 'HA' Group between different time intervals(Paired t-test)

In HA group, the change in mean height was not statistically significant between 7th day & 1st month (P>0.05), 7th day & 6th month (P>0.05), 1st & 3rd month (P>0.05), 1st & 6th month (P>0.05) as well as 3rd & 6th month (P>0.05).

TABLE 7: Co	mparison of	width within	'HA' Group	between differ	ent time interv	als (Paired	l t-test)
Time Interval	n	Mean	Std Dev	SE of Mean	Mean Difference	t	P- Value
7th Day	29	5.19	0.72	0.13			
1 st Month	29	5.28	0.65	0.12	-0.093	-2.024	0.053
7th Day	29	5.19	0.72	0.13			
3 rd Month	29	5.33	0.67	0.12	-0.145	-2.763	0.010*
7th Day	27	5.23	0.68	0.13			
6 th Month	27	5.38	0.61	0.12	-0.152	-2.733	0.011*
1 st Month	29	5.28	0.65	0.12	0.050	0.70.6	0.011#
3 rd Month	29	5.33	0.67	0.12	-0.052	-2.726	0.011*
1 st Month	27	5.32	0.61	0.12	0.070		0.0001
6 th Month	27	5.38	0.61	0.12	-0.059	-3.309	0.003*
3 rd Month	27	5.37	0.62	0.12	0.01 7	0.10.6	0.0424
6 th Month	27	5.38	0.61	0.12	-0.015	-2.126	0.043*

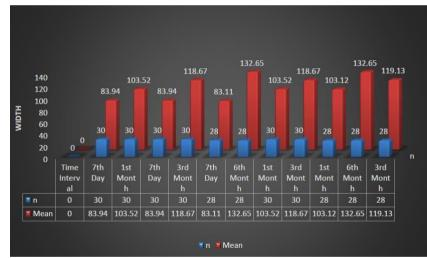

GRAPH 7: Comparison of bone width within 'HA' Group between different time intervals (Pairedt-test)

In HA group, the change in mean width was not statistically significant between 7^{th} day & 1^{st} month (P>0.05). It was found to be statistically significant between 7^{th} day & 3^{rd} month (P<0.05), 7^{th} day & 6^{th} month (P<0.05), 1^{st} & 3^{rd} month (P<0.05), 1^{st} & 6^{th} month (P<0.01) as well as 3^{rd} & 6^{th} month (P<0.05).

Time Interval n		Mean	Std Dev	SE ofMean	Mean	t	P-Value
					Difference		
7th Day	29	76.70	21.69	4.03			
1 st Month	29	93.20	17.00	3.16	-16.499	-4.487	< 0.001*
7th Day	29	76.70	21.69	4.03			
3 rd Month	29	108.12	16.28	3.02	-31.423	-7.194	<0.001*
7th Day	27	77.44	22.25	4.28			
6 th Month	27	122.98	17.22	3.31	-45.547	-9.379	< 0.001*
1 st Month	29	93.20	17.00	3.16			
3 rd Month	29	108.12	16.28	3.02	14.924	-6.413	<0.001*
1 st Month	27	94.56	16.52	3.18			
6 th Month	27	122.98	17.22	3.31		-9.924	<0.001*
3 rd Month	27	109.71	15.01	2.89			
5 th Month	27	122.98	17.22	3.31	-13.273	-7.043	<0.001*

Comparison of density within 'HA'	Group between different time	e intervals (Paired t-test)
	T	

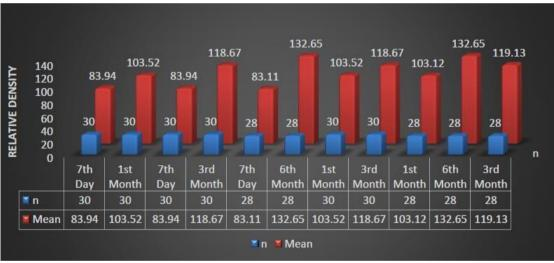

GRAPH 8: Comparison of density within 'HA' Group between different time intervals

In HA group the change in mean density was found to be statistically significant between 7th day & 1st month (P<0.001), 7th day & 3rd month (P<0.001), 7th day & 6th month (P<0.001), 1st & 3rd month (P<0.001), 1st & 6th month (P<0.001).

	-	-		-	een different time		
Time	n	Mean	Std Dev	SE of	Mean	t	P-
Interval				Mean	Difference		Value
7th Day	30	11.62	1.15	0.21	-0.843	-13.922	<0.001*
1 st Month	30	12.46	1.06	0.19			
7th Day	30	11.62	1.15	0.21			
3 rd Month	30	12.42	1.03	0.19	-0.800	-10.931	< 0.001*
7th Day	28	11.63	1.17	0.22			
6 th Month	28	12.70	1.05	0.20	-1.071	-13.218	<0.001*
1 st Month	30	12.46	1.06	0.19	0.043	1.367	0.182
3 rd Month	30	12.42	1.03	0.19			
1 st Month	28	12.48	1.08	0.20	-0.221	-5.612	<0.001*
6 th Month	28	12.70	1.05	0.20			
3 rd Month	28	12.44	1.05	0.20		-21.166 <	
6 th Month	28	12.70	1.05	0.20	-0.268		<0.001*

Comparison of height within DFDB.	A Group between different tin	ne intervals (Paired t-test)
	- · · · · · · · · · · · · · · · · · · ·	

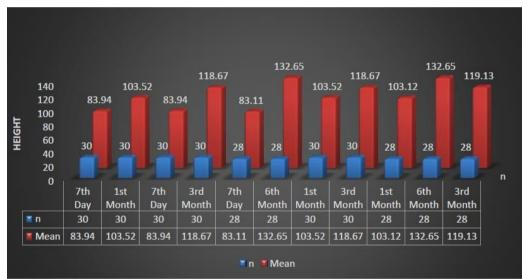

GRAPH 9: Comparison of height within 'DFDBA' Group between different time intervals

In DFDBA group the change in mean height was found to be statistically significant between 7th day & 1st month (P<0.001), 7th day & 3rd month (P<0.001), 7th day & 6th month (P<0.001), 1st & 6th month (P<0.001) as well as 3rd & 6th month (P<0.001). It was not found to be statistically significant between 1st & 3rd month (P>0.05).

Time Interval	n	Mean	StdDev	SE ofMean	Mean Difference	t	P- Value
7th Day	30	4.81	0.76	0.14	-0.127	-5.400	<0.001*
1 st Month	30	4.94	0.74	0.14			
7th Day	30	4.81	0.76	0.14	-0.227	-6.758	<0.001*
3 rd Month	30	5.04	0.75	0.14			
7th Day	28	4.81	0.78	0.15			
6 th Month	28	5.11	0.79	0.15	-0.300	-8.508	<0.001*
1 st Month	30	4.94	0.74	0.14	-0.100	-3.429	0.002*
3 rd Month	30	5.04	0.75	0.14			
1 st Month	28	4.94	0.76	0.14	-0.179	-4.362	<0.001*
6 th Month	28	5.11	0.79	0.15			
^{3rd Month}	28	5.04	0.77	0.15	-0.079	-3.777	0.001*
6 th Month	28	5.11	0.79	0.15			

Comparison of width within 'DFDBA' Group between different time intervals:

*denotes significant difference

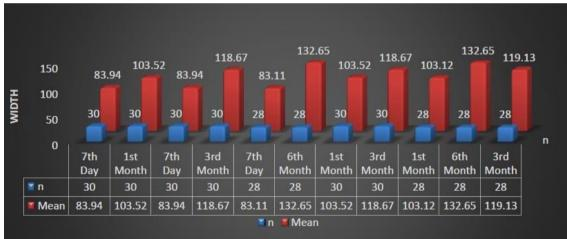

GRAPH 10: Comparison of width within 'DFDBA' Group between different time intervals

In DFDBA group the change in mean DFDBA was found to be statistically significant between 7th day & 1st month (P<0.001), 7th day & 3rd month (P<0.001), 7th day & 6th month (P<0.001), 1st & 3rd month (P<0.01), 1st & 6th month (P<0.001) as well as 3rd & 6th month (P<0.01).

Time	n	Mean	Std Dev	SE of	Mean	t	P-Value
Interval				Mean	Difference		
7th Day	30	83.94	17.13	3.13			
1 st Month	30	103.52	21.20	3.87	-19.582	-8.146	<0.001*
7th Day	30	83.94	17.13	3.13			
3 rd Month	30	118.67	15.43	2.82	-34.730	-14.056	<0.001*
7th Day	28	83.11	17.44	3.30			
6 th Month	28	132.65	14.68	2.77	-49.545	-20.593	< 0.001*
1 st Month	30	103.52	21.20	3.87	-15.148	-5.955	<0.001*
3 rd Month	30	118.67	15.43	2.82			
1 st Month	28	103.12	21.88	4.13			
6 th Month	28	132.65	14.68	2.77		-11.457	<0.001*
3 rd Month	28	119.13	15.79	2.98			
6 th Month	28	132.65	14.68	2.77	-13.524	-13.383	< 0.001*

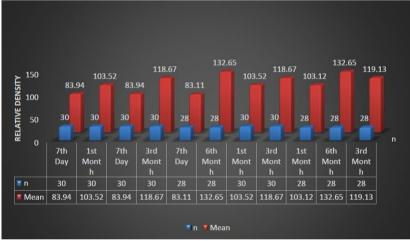

GRAPH 11: Comparison of density within 'DFDBA' Group between different time intervals

In DFDBA group the change in mean density was found to be statistically significant between 7th day & 1st month (P<0.001), 7th day & 3rd month (P<0.001), 7th day & 6th month (P<0.001), 1st & 3rd month (P<0.001), 1st & 6th month (P<0.001).

IV. DISCUSSION

To achieve a predictable esthetic and functional restoration of the missing teeth, it is important to preserve the dimensions of alveolar ridge width and height after tooth extraction. Following extraction of tooth, various patterns of bone resorption occurs especially on the buccal side, therefore socket preservation plays a very crucial role in maintaining adequate bone height, width and density, as this may lead to esthetic and functional defects so severe that implant placement can be difficult or impossible without using augmentation procedures and; alsocan interfere with the use of removable dentures.

The literature suggests various methods ridge preservation and augmentation techniques that are available to minimize and restore available bone. Numerous grafting materials, such as autografts, allografts, xenografts, and alloplasts, currently are used for ridge preservation. Other materials, such as growth factors, also can be used to enhance biologic outcome.

Alveolar ridge bone resorption is a biologic phenomenon of bone remodeling that occurs following

tooth extraction and cannot be prevented. Araujo et al.²⁵ found that the coronal aspect of buccal bone was often comprised only of bundle bone and hypothesized that, this bundle bone would resorb after tooth extraction. Other authors proposed that surgical trauma during extraction results in the separation of the periosteum from the underlying bone, causing vascular damage and an acute inflammatory response, which mediates bone resorption. Leblebicioglu et al.²⁵ have shown that ridge height loss is greater in mandibular than maxillary sites, and ridge width loss is greater on the buccal plate in both the mandibular and maxillary sites. Thinner buccal plates also appear to be associated with more post-extraction resorption²⁵. Other studies have shown that elevating a full mucoperiosteal flap may be associated with bone loss following tooth extraction²⁵, resulting in approximately 0.6 mm of crestal bone loss²⁵. The vertical linear extent of alveolar bone resorption occurs primarily during the first 3–6 months following extraction²⁵. The buccal plate of bone is the most affected because its crestal portion is comprised solely of bundle bone. It is also generally thinner than the lingual platal plate, about 0.8 mm at the anterior teeth and 1.1 mm at the premolar teeth²⁵.

Aimetti²⁶ in his study of extraction sockets with no ridge preservation, after three months observed a mean vertical reduction of 1.2 ± 0.8 mm at the buccal aspects of the edentulous ridge, a 0.9 ± 1.1 mm loss at the palatal aspects, and a 0.5 ± 0.9 mm loss at the interproximal sites, and horizontal bone resorption of 3.6 ± 0.72 mm.

Wound healing in the extraction sockets occurs through a number of processes, including hematoma and clotting, formation of granulation tissue, re-epithelialization, replacement of granulation tissue with connective tissue, and bone formation. In the first few minutes after tooth extraction, a blood clot consisting of erythrocytes and platelets that are trapped in a fibrous matrix forms within the extraction socket. Granulation tissue, a new connective tissue that is highly vascularized, then starts to form after 48h and is completed by day seven. The granulation tissue is totally replaced by connective tissue in about 30 days. Concurrently, re-epithelialization starts after four days and is completed around six weeks, depending on the site of the extracted tooth. After six weeks, osteogenic cells from the apical aspects and the walls of the socket migrate into the developing granulation tissue, differentiate into mature osteoblasts, and initiate bone deposition that will be completed in 4–6 months.

Although studies have shown that ridge preservation does not completely prevent bone loss, it aids in reducing the extent of that loss. In a systematic review, Vittorini *et al.*²⁵ concluded that ridge preservation has a slight advantage over no treatment due to less horizontal and vertical bone loss. In their meta-analysis, they noted that following tooth extraction, it is preferable to perform ridge preservation at esthetic areas where the buccal bone thickness is less than 1.5 to 2mm when several teeth are extracted or when anatomical structures such as the maxillary sinus and mandibular canal are located in immediate proximity.

In a clinical and histological study on maxillary and mandibular extraction sockets, Iasella *et al.*²⁵ found a significant difference in the horizontal alveolar ridge dimensional changes between extraction with no preservation (EXT) (decreased from 9.1 ± 1.0 mm to 6.4 ± 2.2 mm). Ridge preservation (RP) (decreased from 9.2

 \pm 1.2 mm to 8.0 \pm 1.4 mm) using freeze-dried bone allograft and collagen membrane, favoring preservation (a difference of 1.6 mm). In addition, a significant difference was observed in the vertical dimension. For the RP group, there was a gain of 1.3 ± 2.0 mm vs. a loss of 0.9 ± 1.6 mm for the EXT group (a difference of 2.2 mm). Barone *et al.*²⁵ found that an alveolar ridge preservation technique with collagenated porcine bone and a resorbable membrane was able to limit the vertical changes after tooth extraction. In his study, the control group showed vertical bone resorption of 1 ± 0.7 mm, 2.1 ± 0.6 mm, 1 ± 0.8 mm, and 2 ± 0.73 mm at the mesial, buccal, distal, and lingual sites, respectively, vs. 0.3 ± 0.76 mm, 1.1 ± 0.96 mm, 0.3 ± 0.85 , and 0.9 ± 0.98 mm at the mesial, buccal, distal, and lingual sites in the test group, respectively. Also, ridge preservation demonstrated better efficacy in the horizontal dimension (-3.6 ± 0.72 in control vs. -1.6 ± 0.55 mm in test sites). Aimetti *et al.*²⁵ also found less vertical and horizontal changes when ridge preservation was performed using calcium sulfate hemihydrate than extraction with no preservation. Ultimately, the indications for ridge preservation include maintenance of the existing hard and soft tissues of the alveolar ridge, and to simplify subsequent treatment (such as implant or denture placement).

Allografts can be fresh-frozen, freeze-dried, or demineralized freeze-dried. The use of freeze-dried bone allografts (FDBA) and demineralized freeze-dried bone allografts (DFDBA) has reduced the problem of immunogenicity that was associated with fresh-frozen bone. They are the most common allografts used currently for ridge preservation²⁸. FDBA revascularization occurs through integration/replacement (creeping substitution) at the recipient site and the formation of connective tissue areas. Small particles of the allograft may remain for several months to a year before they are completely resorbed^{27,28}. Al-Ghamdi *etal.*²⁵ suggested that FDBA is only osteoconductive, while DFDBA can be both osteoconductive and osteoinductive.

DFDBA showed more vital bone and less residual grafting material compared to FDBA when placed in extraction sockets 19 weeks after extraction. The extent of allograft osteoinductivity depends on the donor age and the amount of bone morphogenetic proteins (BMPs) present in the graft. Grafts obtained from younger donors generally have more BMPs and are more osteoinductive²⁵. FDBA and DFDBA have been widely used for regenerative therapy and ridge preservation. In a histological study, Yukna and Vastardis²⁵ compared bone regeneration with FDBA or DFDBA and noted more regeneration with DFDBA. Dahlin²⁵ also showed that the reconstruction of atrophic maxillae with DFDBA, combined with guided bone regeneration (GBR technique), could be performed with similar treatment outcomes to autologous bone obtained from the iliac crest. To avoid disease transmission from allografts, several chemical and physical processing techniques have been used. Chemical treatment with agents, such as 5% peracetic acid, 0.1% ethylene-diamine-tetraacetic acid, or 0.1% sodium dodecylsulfate, can alter the bone structure but may not sufficiently inactivate pathogens. Physical treatment, such as ultrasonication, may alter the microcrystal structure of bone mineral and denature organic components. With FDBA and DFDBA, more satisfactory results have been obtained through lyophilization, but cellular debris might remain after this treatment that could interfere with healing. Tutoplast[™] processing uses a multi-step preservation and sterilization process to remove tissue antigenic properties and is reported to inactivate pathogens without changing the structure, biomechanics, and convertibility of the tissues²⁵.

Platelet-rich fibrin (PRF) a natural fibrin matrix, is an immune and platelet concentrate collecting on a single fibrin membrane, containing all the constituents of a blood sample which are favourable to healing and immunity.^[6] PRF first described by Choukroun *et al.*²⁷ is a new second generation of platelet concentrate It is simply centrifuged blood without any addition. PRF consists of a fibrin matrix polymerized in a tetra molecular structure, within corporation of platelets, leucocytes, cytokines, and circulating stem cells²⁷. Clinical studies reveal that this biomaterial would be a favourable matrix for the development of a coherent healing, without any inflammatory excess. PRF in the form of a platelet gel can be used in conjunction with bone grafts, which has several advantages, such as promoting wound healing, bone growth and maturation, wound sealing and haemostasis, and imparting better handling properties to graft materials²⁷. It can also be used as a membrane. Many clinical trials suggest the combination of bone grafts and PRF to enhance bone density.

PRF has several advantages. It eliminates redundant process of adding bovine thrombin to promote conversion of fibrinogen to fibrin, which is necessary in PRP²⁷. The use of anticoagulants also is avoided. Conversion of fibrinogen to fibrin takes place slowly with small quantities of physiologically available thrombin present in the blood sample itself. Thus, a physiologic architecture, which is very favourable to the healing process, is obtained due to slow polymerization. The fibrin network generated here is very similar to a natural one, and leads to a more efficient cell migration and proliferation, and thus cicatrization. Slow polymerization during PRF processing leads to the intrinsic incorporation of platelet cytokines and organic chains in the fibrin meshes. This result would imply that PRF, unlike the other platelet concentrates would be able to release cytokines during the fibrin matrix remodelling. Such a mechanism might explain the clinically observed healing properties of PRF. And PRF has asupportive effect on the immune system.

The nature of extraction socket is such that it can cause the loss of the majority of bonegraft⁷. Therefore, to avoid the loss of graft material, PRF was used in a both the groups. PRF not only avoids the loss of graft material but also induces, stabilizes wound and promote blood clot formation. Among all the available membrane PRF was preferred due to its easy procurement, decreased immune reaction as it is prepared from patients own blood and hemostatic activity that can facilitate clot formation and would stabilization. It also promotes cell migration, and primary wound coverage maximum efforts were made to achieve complete coverage of membrane, but complete coverage was not obtained in all cases. In a study done by Nam and Park⁷ in 2009 showed that if membrane exposure occurs during the healing phase, it does not affect the outcome of ridge preservation. In the present study there was uneventful healing noted in all the cases except in two, where sloughing of tissue was seen⁷.

Calcium hydroxyapatite (HA) is a biocompatible osteo-conductive material, HA has low-density ultraporous structure, which allows migration of osteoblasts, fibroblasts and osteoclasts, providing a scaffold for bone to grow

⁵. Calcium HA can be obtained from natural sources as well as from a synthetic process. Hydroxyapatite is an apatite of calcium phosphate, Ca10(PO4)6 (OH)2, a ceramic naturally found in vertebrate tooth and bone. The compound has a Ca/P mole ratio of 1.67, and is formed by precipitation of calcium nitrate and ammonium dihydrogen phosphate. Each pore is 100-140Um with constant inter-porous distance. Hydroxyapatite alone has been found to be insufficient for formation of bone in numerous studies. Hydroxyapatite has only osteoconductive properties. Mixing it with autologous bone marrow or graft would provide an osteoinductive stimulus.

While comparing the statistical analysis results of GROUP A and GROUP B obtained in our study, it was seen that pain was present in 10% of cases, in HA group, whereas in DFDBA group pain was present in 13% of cases. Wound healing was uneventful in 97% of cases, in Ha group, whereas in DFDBA group wound

healing was uneventful in 93% of cases. Our study demonstrated that HA graft material is better than DFDBA in terms of painand wound healing.

On radiographic assessment, on 7^{th} day, though higher mean height was recorded in HA group compared to DFDBA group, the difference between them was not statistically significant (P>0.05). Higher mean height was recorded in DFDBA group compared to HA group and the difference between them was statistically significant (P<0.05) at 1^{st} , 3^{rd} and 6^{th} month. This is consistent with the earlier studies done using DFDBA alone for the purpose of socket preservation. The use of PRF along with DFDBA has significant advantages over the use of DFDBA alone. Use of PRF aids in retaining of the bone graft material within the walls of the socket, as it is a fibrin clot, it aids in the arrest of bleeding as well. However, statistically significant improvement was not noted with respect to height from baseline to 180 days in both the groups. It showed similar results in terms of height, post-operatively.

In addition, there was no statistical difference in bone width between GROUP A and GROUP B. These findings were contrary to the findings reported in the study by Simon etal²⁸ showing mean width socket resorption of 0.57mm with PRF after 4 months and confirmed a significant advantage in the preservation of post extraction alveolar ridge dimension with the use of PRF²⁸. Relative bone density evaluation demonstrated that, on 7th day, though higher mean density was recorded in DFDBA group compared to HA group, the difference between them was not statistically significant (P>0.05). Higher mean density was recorded in DFDBA group compared to HA group and the difference between them was statistically significant (P<0.05) at 1st, 3rd and 6th month post extraction.

However, despite all attempts being made to carry out a study, which considers all the required parameters, following are some limitations that do exist in this study as well. In this study, intraoral radiographic technique was used to measure the bone width and height changes. However, the use of cone beam computed tomography could have been done to achieve more accurate results.

V. CONCLUSION

In our study, we compared efficacy of Demineralized Freeze Dried Bone Allograft (DFDBA) with Platelet Rich Fibrin (PRF), and Hydroxyapatite Bone Graft (HA) with Platelet Rich Fibrin (PRF) in healing of extraction socket of maxillary teeth. Both the modalities can be performed with relative ease and comfort for the patient undergoing extraction. DFDBG and PRF have exhibited significantly better radiographic parameters like bone height and density when compared with HA and PRF group, in the management of ridge preservation in maxillary extraction sockets, as evaluated during the follow up period. However, there was no statistically significant difference in the bone width between the two groups. The results of this study showed significant upsurge in ridge height for both groups at 180 days. Our observations showed that the extent of bone density was found to be greater in DFDBG and PRF when compared to HA with PRF. This procedure would benefit the patient by providing ridge form to meet functional and esthetic needs and spare from future ridge augmentation procedure. It can be concluded that the overall summation of the results of the study showed that DFDBG and PRF seem to offer better clinically and radiographically significant results than HA with PRF in the management of ridge preservation in maxillary extraction sockets. Moreover, DFDBG & PRF definitely promote better osseous regeneration over HA with PRF in terms of uniformity and density of regenerated bone, which is statistically significant.

BIBLIOGRAPHY

[1]. Guptha D, Gundannavar G, Chinni Dd, Alampalli Rv. Ridge Preservation Done Immediately Following Extraction Using Bovine Bone Graft, Collagen Plug and Collagen Membrane. Int J Oral Implantol Clin Re 2012;3(1):8-16.

[2]. Tomlin EM, Nelson SJ, Rossmann JA. Ridge Preservation for Implant Therapy: A Review of the Literature. The Open Dent J 2014;8(1):66-76.

[3]. Goyal M, Mittal N, Gupta G K, Singhal M. Ridge augmentation in implant dentistry. J Int Clin Dent Res Organ 2015;7:94-112.

[4]. Sykaras N, Opperman LA. Bone morphogenetic proteins (BMPs): how do they function and what can they offer the clinician? J Oral Sci 2003;45(2):57-73.

[5]. Mishra S, Singh RK, Mohammad S, Pradhan R, Pal US. A Comparative Evaluation of Decalcified Freeze Dried Bone Allograft, Hydroxyapatite and Their Combination in Osseous Defects of the Jaws. J Maxillofac OralSurg.2010Sep;9(3):236–240.

[6]. Naik B, Karunakar P, Jayadev M, Marshal V R. Role of Platelet rich fibrin in wound healing: A critical review. J Conserv Dent. 2013 Jul- Aug;16(4):284–293.

[7]. Thakkar DJ, Neeraj CD, Narayankar SD. A comparative evaluation of extraction socket preservation with demineralized freeze-dried bone allograft alone and along with platelet-rich fibrin: A clinical and radiographic study. Contemp Clin Dent. 2016 Jul-Sep;7(3):371–376.

[8]. Arenaz BJ, Luaces RR, Sironvalle SS, Otero RA, Charro HE, Patiño SB, García RA, Ferreras GJ, Vázquez MI, Lorenzo-FF, Martín SR, López CJL. A comparative study of platelet-rich plasma, hydroxyapatite, demineralized bone matrix and autologous bone to promote bone regeneration after mandibular impacted third molar extraction. Med OralPatolOralCirBucal.2010May1;15(3):e483-9

[9]. BeckerW, Becker BE, Caffesse R. A comparison of demineralized freeze-dried bone and autologous bone to induce bone formation in human extraction sockets. JPeriodontol.1994Dec;65(12):1128-33

[10]. Das S, Jhingran R, Bains VK, Madan R, Srivastava R, Rizvi I. Socket preservation by beta-tri-calcium phosphate with collagen compared toplatelet-rich fibrin: A clinico-radiographic study. EuropeanJournalofDentistry.2016;10(2):264-276.

[11]. Dutta SR, Passi D, Singh P, Sharma S, Singh M, Srivastava DA. A randomized comparative prospective study of platelet-rich plasma, platelet- rich fibrin, and hydroxyapatite as a graft material for mandibular third molar extraction socket healing. NatlJMaxillofacSurg2016; 7:45-51

[12]. Baniasadi B, Evrard L. Alveolar Ridge Preservation After Tooth Extraction with DFDBA and Platelet Concentrates: A Radiographic Retrospective Study. The Open Dentistry Journal. 2017; 11:99-108.doi:10.2174/1874210601711010099.

[13]. Yelamali T, Saikrishna D. Role of Platelet Rich Fibrin and Platelet Rich Plasma in Wound Healing of Extracted Third Molar Sockets: A Comparative Study. Journal of Maxillofacial & Oral Surgery.2015;14(2):410-416.doi:10.1007/s12663-014-0638-4

[14]. Miron RJ, Fujioka KM, Hernandez M, Kandalam U, Zhang Y, Ghanaati S, Choukroun J. Injectable platelet rich fibrin (i-PRF): opportunities in regenerative dentistry? ClinOralInvestig.2017Nov;21(8):2619-2627.doi:10.1007/s00784-017-2063-9.

[15]. Suttapreyasri S, Leepong N. Influence of platelet-rich fibrin on alveolar ridge preservation. JCraniofacSurg. 2013 Jul;24(4):1088-94. doi:10.1097/SCS.0b013e31828b6dc3.

[16]. Anwandter A, Bohmann S, Nally M, Castro AB, Quirynen M, Pinto N. Dimensional changes of the post extraction alveolar ridge, preserved with Leukocyte- and Platelet Rich Fibrin: A clinical pilot study. J Dent. 2016Sep; 52:23-9.doi:10.1016/j.jdent.2016.06.005.

[17]. Varghese MP, Manuel S, Kumar LKS. Potential for Osseous Regeneration of Platelet-Rich Fibrin-A Comparative Study in Mandibular Third Molar Impaction Sockets. J Oral Maxillofac Surg. 2017 Jul;75(7):1322-1329.doi:10.1016/j.joms.2017.01.035.

[18]. Baslarli O, Tumer C, Ugur O, Vatankulu B. Evaluation of osteoblastic activity in extraction sockets treated with platelet-rich fibrin. Med OralPatolOralCirBucal. 2015Jan1;20(1):e111-6

[19]. Fickl S, Fischer K, Petersen N, Happe A, Schlee M, Schlagenhauf U, Kebschull M. Dimensional Evaluation of Different Ridge Preservation Techniques: A Randomized Clinical Study. Int J Periodontics RestorativeDent.2017May/Jun;37(3):403-410.doi:10.11607/prd.2629.

[20]. Yerke LM, Jamjoom A, Zahid TM, Cohen RE. The Effect of Platelet-Rich Fibrin, Calcium Sulfate Hemihydrate, Platelet-Rich Plasma and Resorbable Collagen on Soft Tissue Closure of Extraction Sites. J FunctBiomater.2017May25;8(2).doi:10.3390/jfb8020017.

[21]. Sadeghi R, Babaei M, Miremadi SA, Abbas FM. A randomized controlled evaluation of alveolar ridge preservation following tooth extraction using deproteinized bovine bone mineral and demineralized freeze-dried bone allograft. DentResJ(Isfahan).2016Mar-Apr;13(2):151-9.

[22]. Wood RA, Mealey BL. Histologic comparison of healing after tooth extraction with ridge preservation using mineralized versus demineralized freeze-dried bone allograft. JPeriodontol. 2012 Mar;83(3):329-36. doi:10.1902/jop.2011.110270

[23]. Froum S, Cho SC, Rosenberg E, Rohrer M, Tarnow D. Histological comparison of healing extraction sockets implanted with bioactive glassor demineralized freeze-dried bone allograft: a pilot study. JPeriodontol.2002Jan;73(1):94-102

[24]. Walker CJ, Prihoda TJ, Mealey BL, Lasho DJ, Noujeim M, Huynh-Ba G. Evaluation of Healing at Molar Extraction Sites With and WithoutRidge Preservation: A Randomized Controlled Clinical Trial. J Periodontol. 2017Mar;88(3):241-249. doi: 10.1902/jop.2016.160445.
[25]. Jamjoom A, Cohen RE. Grafts for Ridge Preservation. J. Funct. Biomater. 2015;6:833-848. doi:10.3390/jfb6030833

[26] Brandam L, Malmstrom H, Javed F, Guirado JLC, Romanos GE. Ridge Preservation Techniques in the Anterior Esthetic Zone. Implant Dent 2015;24(6):699–712

[27]. Saluja H, Dehane V, Mahindra U. Platelet-Rich fibrin: A second generation platelet concentrate and a new friend of oral and maxillofacial surgeons. *Annals of Maxillofacial Surgery*. 2011;1(1):53-57. doi:10.4103/2231-0746.83158.

[28]. Alzahrani AA, Murriky A, Shafik S. Influence of platelet rich fibrin on post-extraction socket healing: A clinical and radiographic study. *The Saudi Dental Journal*. 2017;29(4):149-155.doi:10.1016/j.sdentj.2017.07.003.